

ISSN: 2148-6832 Lycia Press LONDON UK

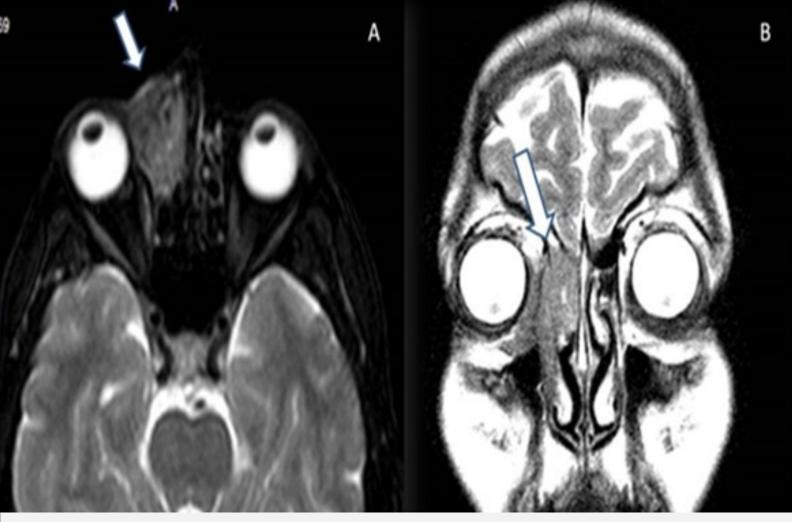

MEDICAL SCIENCE & DISCOVERY

Small B cell non-Hodgkin Lymphoma

## **High Lights**

- intramuscular injection of diclofenac sodium with negative pressure wound therapy followed by skin graft
- Use of Algorithm for the Diagnosis of Mycobacterium Tuberculosis
- Superficial Fungal Infections in Children
- Swyer syndrome after bilateral gonadectomy and adjuvant chemotherapy

## International Journal of Medical Science and Discovery

Open Access Scientific Journal July 2016, Vol.3, No.7

www.medscidiscovery.com

Medical Science and Discovery (http://www.medscidiscovery.com) is an international open access, peer-reviewed scientific research journal that provides rapid publication of articles in all disciplines of human health, clinical and basic medical science such as Biophysics, Biochemistry, Histology, Physiology, Genetics, Pathology, Toxicology, Anatomical Sciences, Pharmacology, Embryology, Internal and Surgical Medicine.

The policy of top priority of MSD is to put forward and highlight medical innovations and inspiring patents.

MSD offers an exceptionally fast publication schedule including prompt peer-review by the experts in the field and immediate publication upon acceptance. The editorial board aims at reviewing the submitted articles as fast as possible and promptly including them in the forthcoming issues.

This journal is published under ethical publishing policy of international scientific Bioethics and publication rules.

MSD supports the Open Access Initiative. Abstracts and full texts (HTML and PDF format) of all articles published by MSD are freely accessible to everyone immediately upon publication.

Medical Science and Discovery has scientific affiliation with Istanbul University, Cerrahpaşa Medical Faculty and Dr. Ersin Arslan Training and Research Hospital, Gaziantep, Turkey

Indexed Databases: NLM Cataloq, Chemical Abstracts (CAS), Index Copernicus, Open Air, ULRICHS Database, Proquest, Advanced Science Index, Turkish Citation Index, Tubitak Ulakbim, Research Bible, Scholar Google

Medical Science and Discovery is an international open access, peer-reviewed scientific research journal. All concession and copyrights belonging to Zafer Akan as Founder

ISSN: 2148-6832 (Print) E-ISSN: 2148-6832 (Online) Category: Multi Disciplinary Health Science Journal Abbreviated key title: Med. Sci. Discov. Frequency: Monthly Review System: Double Blind Peer Review Circulation: Globally, Online, Printed Article Processing Charge (APC): US\$ 100 Licensing: CC-BY-NC 4.0 International License Environmental Editor-in-Chief: Assoc. Prof. Dr. Zafer AKAN Established: 30.04.2014 Address: CBU, Faculty of Medicine Dept. of Biophysics, Manisa, TURKEY Web address: www.medscidiscovery.com; http://dergipark.ulakbim.gov.tr/msd E-mail : editor [at] medscidiscovery.com Phone : +90 236 233 1920 / 213

Desing and preperation of PDFs, Language editing, Web site design, Graphical design Services of international Journal of Medical Science and Discovery has been contracted with Lycia Press LONDON, UK (as Publisher), by the MSD Board of Directors

Publisher: Lycia Press Inc. Address: 3rd Floor 86 - 90 Paul Street, EC2A 4NE, London, UK Web address: www.lycians.com Phone : +44 0 203 322 3097 E-mail : office [at] lycians.com E-mail : info [at] lycians.com

## Editorial Board of Medical Science and Discovery

	Honorary Editors	
Prof. Dr.	Aziz Sancar	University of North Caroline, Dept. of Biochemistry-Biophysics, Chapel Hill, NC, USA
Prof. Dr.	Giancarlo BAROLAT	Barolat Institute, 1721 E 19th Ave #434, Denver, CO 80218, USA
Prof. Dr.	Joyce REARDON	University of North Caroline, Dept. of Biochemistry-Biophysics, Chapel Hill, NC, USA
Prof. Dr.	Metin TULGAR	Yuzuncu Yil University, School of Medicine, Dept. of Biophysics, Van, TR
	Deputy Editors	
Assoc. Prof.	Michael George KEMP	University of North Carolina, 120 Mason Farm Road, Campus Box 7260, Genetic Medicine Bldg Room 3010 Chapel Hill, NC 27599 USA
	Associate Editors	
Assist Prof. Dr.	Younes El Bouzekri EL IDRISSI	Place Aboubakr, Imm 22, App 6, Bd Fal ould oumeir, Agdal Rabat
Assist Prof. Dr.	Yusuf Kemal DEMIR	Marmara University, Faculty of Pharmacy, Dept. of Pharmaceutical Tech. Istanbul TR
Prof. Dr.	Nobuo INOTSUME	Hokkaido Pharmaceutical University, Clinical Pharmacology, Hokkaido AC, JAPAN
Assist Prof. Dr.	Secil ILHAN YILMAZ	Erciyes University, Genom and Stem Cell Research Center, Kayseri, TR
	Internal Medicine	
Assoc. Prof. Dr.	Hasan GUNGOR	Adnan Menderes University, Faculty of Medicine Dept. of Cardiology, Aydin, TR
Asist. Prof. Dr.	Adnan ÇOBAN	Halic University, Faculty of Medicine Dept. of Psychiatry, Istanbul
Asist. Prof. Dr.	Ahmet ÇİNKAYA	CBU, Faculty of Medicine, Dept. of Radiation Oncology
Asist. Prof. Dr.	Ahmet YILMAZ	Dicle University, Faculty of Medicine, Dept. of Family Medicine
Prof. Dr.	Ali Rıza Bilge	CBU, Faculty of Medicine, Dept. of cardiology, Manisa, TR
Assoc. Prof. Dr.	Alparslan ŞAHİN	Dicle University, Faculty of Medicine, Dept. of Eye
Prof. Dr.	Ayşe YÜKSEL	Yuzuncu Yil University, Faculty of Medicine, Dept. of Public Health, Van
Assoc. Prof. Dr.	Bekir Serhat YILDIZ	PAU, Faculty of Medicine, Dept. of Cardiology, Denizli, Turkey
Asist. Prof. Dr.	Gökmen BILGILI	CBU, Faculty of Medicine, Dept. of Neonatology, Manisa, TR
Prof. Dr.	Hatice Sınav USLU	ISMU, Faculty of Medicine, Dept. of Nucleer Medicine, Istanbul, TR
Prof. Dr.	Hikmet YILMAZ	CBU, Faculty of Medicine, Dept. of Neurology, Manisa, TR
Assoc. Prof. Dr.	Huseyin GUDUCUOGLU	YYU Faculty of Medicine, Dept. of Microbiology, Van
Asist. Prof. Dr.	Murat ÖZSARAÇ	CBU, Faculty of Medicine, Dept. of Emergency Medicine
Prof. Dr.	Muzaffer POLAT	CBU, Faculty of Medicine, Dept. of Pediatric Neurology
Assist. Prof. Dr.	Nesrin CEYLAN	Ankara Children's Health, Training and Research Hospital, Department of
		Hematology Oncology, Ankara, Turkey
Prof. Dr.	Talat ECEMIS	CBU, Faculty of Medicine, Dept. of Microbiology, Manisa, TR
Asist. Prof. Dr.	Tarık ULUCAY	CBU, Faculty of Medicine, Dept. of Forensic Medicine

#### **Surgical Medicine**

Assoc. Prof. Dr.	Mustafa USLU
Assoc. Prof. Dr.	Abdullah BOYUK
Assist. Prof. Dr.	Christopher Schmitt
Prof. Dr.	Çetin DİNÇEL
Prof. Dr.	Cuneyt Temiz
Prof. Dr.	Gönül Tezcan KELEŞ
Prof. Dr.	M. Derya BALBAY
Asist. Prof. Dr.	Murat YILDIR
Prof. Dr	Nasuhi Engin AYDIN
Assist. Prof. Dr.	Pinar SOLMAZ HASDEMIR
Assoc. Prof. Dr.	Tevfik GUNES
Assoc. Prof. Dr.	Yusuf Izzettin ALIHANOGL

Duzce University, Faculty of Medicine, Dept. of Orthopedics, Bolu Dicle University, Faculty of Medicine, Dept. of General Surgery University of California, San Francisco Cardiovascular Res. Inst. Hacettepe University, Faculty of Medicine, Dept. of Urology CBU, Faculty of Medicine, Dept. of Neurosurgery, Manisa CBU, Faculty of Medicine, Dept. of Anesthesiology and Rean. Memorial Hospital, Dept. of Urooncology BAU Faculty of Medicine, Dept. of General Surgery Katip Çelebi University, Faculty of Medicine, Dept. of Pathology CBU, Faculty of Medicine, Dept. of Obstetrics and Gynecology, Manisa PAU, Faculty of Medicine, Dept. of Cardiovascular Surgery, Denizli, suf Izzettin ALIHANOGLU PAU, Faculty of Medicine, Dept. of Cardiology, Denizli

	<b>Basic Sciences</b>	
Prof. Dr.	Arash KHAKI	Islamic Azad university ,Tabriz branch ,Dept. of Pathology, Tabriz Iran
Dr.	Alper Tunga ÖZDEMİR	Manisa ME State Hospital Dept. of Medical Biochemistry
Assoc. Prof. Dr	. Anzel BAHADIR	Duzce University, Faculty of Medicine, Dept. of Biophysics, Bolu, TR
Assoc. Prof. Dr	. Ayse Inhan GARIP	Marmara University, Faculty of Medicine, Dept. of Biophysics
Assoc. Prof. Dr	. Bahriye SİRAV	Gazi University, Faculty of Medicine, Dept. of Biophysics
Prof. Dr.	Beki KAN	Acıbadem University, Faculty of Medicine, Dept. of Biophysics
Prof. Dr.	Cevval ULMAN	CBU, Faculty of Medicine, Dept. of Biochemistry, Manisa, TR
Assoc. Prof. Dr	. Gokhan OTO	YYU Faculty of Medicine, Dept. of Pharmacology, Van, TR
Prof. Dr.	Halit DEMİR	YYU Faculty of Science, Dept. of Biochemistry
Prof. Dr.	Hasan YILMAZ	YYU Faculty of Science, Dept. of Parasitology, Van, TR
Prof. Dr.	M. Ali KORPINAR	Istanbul University, Cerrahpasa Medical Faculty, Dept. of Biophysics, Istanbul
Dr.	Muhammed B. BATIR	CBU, Faculty of Medicine, Dept. of Genetic, Manisa, TR
Prof. Dr.	Mustafa ÖZBEK	CBU, Faculty of Medicine, Dept. of Physiology
Asist. Prof. Dr.	Mujdat AYTEKİN	Haliç University, Faculty of Medicine, Dept. of Clinical Biochemistry, Istanbul
Dr.	Ömer KACAR	TUBITAK MAM Dept. of Molecular Biology, Gebze, TR
Asist. Prof. Dr.	Özdemirhan Serçin	Interdisciplinary Research Institute, Université Libre de Bruxelles, Belgium
Prof. Dr.	Seda VATANSEVER	CBU, Faculty of Medicine, Dept. of Histology and Embryology
Prof. Dr.	Sevinç İNAN	CBU, Faculty of Medicine, Dept. of Histology and Embryology
Asist. Prof. Dr.	Shoban GADDAMADI	Washington State University College of Pharmacy, Dept. of Experimental and
		Systems Pharmacology, Spokane, WA, USA
Assoc. Prof. Dr	. Tamer ZEREN	CBU, Faculty of Medicine, Dept. of Biophysics
Prof. Dr.	Tunaya KALKAN	Istanbul University, Cerrahpasa Medical Faculty, Dept. of Biophysics, Istanbul
	Statistical Editor	
Prof. Dr.	Sıddık KESKİN	YYU Faculty of Medicine, Dept. of Medical Statistics
	Language Editor	
Asist. Prof. Dr.	Hakan ERGİN	Istanbul University, Dept. of Foreign Languages
	Editorial Office	
Typist	Office Lycia Press	office@lycians.com
Web	Web Lycia Press	info@lycians.com

## • Important

- MSD is committed to deterring plagiarism, including self-plagiarism. Your manuscript will screen to compare for similarity with published articles.
- For research studies using human or animal subjects, the trial's design, conduct and reporting of results must conform to Good Clinical Practice guidelines (such as the Good Clinical Practice in Food and Drug Administration (FDA)-Regulated Clinical Trials (USA) or the Medical Research Council Guidelines for Good Clinical Practice in Clinical Trials (UK)) and/or to the World Medical Association (WMA) Declaration of Helsinki
- Dear Authors, please upload just these three files to the manuscript submission system
- <u>Title Page Sample</u>
- <u>Manuscript Sample</u>
- <u>Copyright Transfer and Author Consent Form</u>
- Please select Keywords from the MESH source
- (<u>https://www.nlm.nih.gov/mesh/MBrowser.html</u>)
- Manuscripts should be prepared in accordance with the "Uniform Requirements for Manuscripts Submission to Biomedical Journals" proclaimed by the International Committee of Medical Journal Editors (<u>www.icmje.org</u>).
- MSD uses vancouver reference style, please prepare articles due to Vancouver reference style rules.
- •

## Manuscript Preperation Rules

- 1.Cover letter
- **a** A statement that the manuscript has been read and approved by all the authors.
- **b** That the requirements for authorship have been met for all the authors, based on the criteria stated by*ICMJE*.
- **c** Approval of all the authors regarding the order in which their names have appeared.
- **d** That each author confirms the manuscript represents honest work.
- e- The name, address, and telephone number of the corresponding author who is responsible for communicating with other authors about revisions and final approval.
- **f** The letter should give any additional information that may be helpful to the editor, such as the type or format of the article. If the manuscript has been submitted previously to another journal or in another language, it is helpful to include the previous editor's and reviewers' comments with the submitted manuscript, along with the authors' responses to those comments. Submitting previous evaluatory review of another journal accelerates the review process.
- **g-** For accepted manuscripts, the authors are requested to fill and sign the journal's cover letter to express their consent for its publication.
- **h** To reproduce published material, to use illustrations or tables or report information about identifiable people, the author should submit a copy of the permission with the manuscript to the journal.
- 2.Top Ethic Committee Approval

Inclusion of the approval letter from the relevant Ethics Committee or Institution's Review Board regarding the research protocol and the rights of the subjects (if applicable to the study)

## • 3.Top Consent Form

Attach a copy of the consent form to the letter, if applicable. Consent forms would be evaluated by the Ethics Committee and then signed by the participant.

## • 4. Top RCT or NCT Registration

Emailing the letter denoting registration of RCTs or NCTs in domestic or international databases (The trial's registration number needs to be mentioned, too).

- 5. Manuscripts submitted in English, must be type written, double-spaced, on good quality A4 paper, or paper of similar format. Authors are requested to reserve margins of at least 2.5cm all around the paper. Original drawings of photos, tables and figures should be furnished together with the manuscripts.
- 6. Manuscripts should be kept to a minimum length and should be subdivided into labeled sections (Title page, Abstract, Keywords, Introduction, Materials and Methods, Results, Discussion, Conclusion, Acknowledgement, andReferences).
- 7. A title page is to be provided and should include the title of the article, authors' names with full first name (with degrees), authors' affiliation, suggested running title and corresponding author. The affiliation should comprise the department, institution (usually university or company), city and state (or nation). The suggested running title should be less than 50 characters (including spaces) and should comprise the article title or an abbreviated version thereof. For office purposes, the title page should include the name and complete mailing address, telephone and fax number, and email of the one author designated to review proofs.
- 8. An abstract no longer than 250 words for reviews and research articles is to be provided as the second page. Abstract should be structured as objective(s) (including purpose setting), materials and methods, results, and conclusion.

## Case Report

- A case report is a case study, case report, or other description of a case that should contain 1500 2000 words with a structured abstract of 200 words maximum. Case reports should comprise sections of Introduction, Case Presentation, and Conclusions in Abstract and Introduction, Case Presentation, and Discussion in full text with not more than 2 tables or figures and up to 20 references.
- Brief Report
- Brief Reports should contain 1000 2000 words with a structured abstract of 200 words maximum. Short reports should
  comprise sections of Background, Objectives, Materials & Methods, Results and Discussion with not more than 2 tables or
  figures and up to 20 references.
- Short Communication
- Short Communication, follow the instructions for original articles, except that the total word number of the main text (excluding references, tables and figure legends) is limited to 2000 with no more than 2 figures and/or tables and no more than 15 references. An abstract, not exceeding 150 words, should be presented at the beginning of the article.
- News
- News should contain 1000 2000 words with a structured abstract of 200 words maximum. News should comprise sections of Background, Objectives, Materials & Methods, Results and Discussion with not more than 2 tables or figures and up to 20 references.

## Publication Policies

- Manuscripts, or the essence of their content, must be previously unpublished and should not be under simultaneous consideration by another Journal. The authors should also declare if any similar work has been submitted to or published by another Journal. By virtue of the submitted manuscript, the corresponding author acknowledges that all the co-authors have seen and approved the final version of the manuscript. The corresponding author should provide all co-authors with information regarding the manuscript, and obtain their approval before submitting any revisions. Manuscripts are only accepted for publication on the understanding that the authors will permit editorial amendments, though proofs will always be submitted to the corresponding author before being sent finally to press. Prior to the initial submission of a new manuscript, please carefully consider that all authors' names are included as no change to authors' details will be permitted after the acceptance. The decision to accept a contribution rests with the Editorial Board of the MSD.
- Manuscripts will be considered for publication in the form of original articles, Case report, short communications, Letter to editor and review articles. The work should be original or a thorough by an authoritative person in a pertinent field.
- Peer review process
  - All submissions will be reviewed anonymously by at least two independent referees. All manuscripts will be acknowledged upon presenting to the Journal office, provided that all stated requirements are met. Authors are encouraged to suggest names of three expert reviewers, but selection remains a prerogative of the Editor. The whole review process depends on receiving referees comments and revising the manuscripts based on these comments to the author. On receipt of the revised article from the author, and after final approving by referees, the letter of acceptance is issued to the author. Authors have the right to communicate to the editor if they do not wish their manuscript to be reviewed by a particular reviewer because of potential conflicts of interest. No article is rejected unless negative comments are received from at least two reviewers. **MSD employs double blind reviewing process, where both the referee and author remain anonymous throughout the process**.

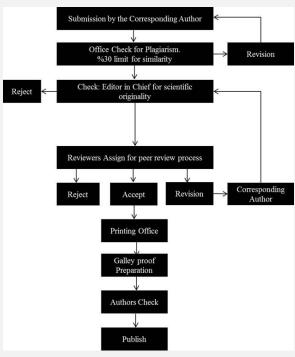

## • Ethical Rules and Rights

## • Conflicts of interest

- Conflicts of interest arise when authors, reviewers, or editors have interests that are not fully apparent and that may influence their judgments on what is published. They have been described as those which, when revealed later, would make a reasonable reader feel misled or deceived. (The Committee on Publication Ethics (COPE) states in its Guidelines on Good Publication Practice 2003).
- Authors should disclose, at the time of submission, information on financial conflicts of interest or other interests that may influence the manuscript. Authors should declare sources of funding for the work undertaken.

## • The Journal's Policy on Plagiarism

• Any practice of plagiarism will not be tolerated by the journal regarding submitted manuscripts. Non-identifiable quoted segments of articles or close paraphrases from other author/s or even submitting the author's previously published work are known as the act of plagiarism by this journal unless proper use of quotations or paraphrasing with decent citation or referencing are in place. Heavy use of one or a couple of articles is discouraged, even if paraphrased fully. Advertent practice of plagiarism will abort reviewing process or later submission to this journal. All submitted articles will evaluate by *iThenticate* software belonged to cross check for stop any plagiarism and improve publication quality.

## • Statement of Human and Animal Rights

- All submitted articles involving human experiments should be performed only in accordance with the ethical standards provided by the responsible committee of the institution and in accordance with the Declaration of Helsinki (as revised in Edinburgh 2000), available at <a href="http://www.wma.net/en/30publications/10policies/b3/index.html">http://www.wma.net/en/30publications/10policies/b3/index.html</a>. Papers describing animal experiments can be accepted for publication only if the experiment conforms the National Institute of Health Guide (National Institute of Health Publications No. 80-23, Revised 1978) for the care and use of Laboratory Animals for experimental procedure. Authors must provide a full description of their anesthetics and surgical procedures. All manuscripts reporting the results of experimental investigations involving human subjects should include a statement confirming the informed consent was obtained from each subject or subject's guardian.
- **Humans:** When reporting experiments on human subjects, authors should indicate whether the procedures followed were in accordance with the ethical standards of the responsible committee on human experimentation (institutional and national) and with the Helsinki Declaration of 1975, as revised in 2008 (5). If doubt exists whether the research was conducted in accordance with the Helsinki Declaration, the authors must explain the rationale for their approach and demonstrate that the institutional review body explicitly approved the doubtful aspects of the study.
- Animals: When reporting experiments on animals, authors should indicate whether the institutional and national guide for the care and use of laboratory animals was followed.
- All animal or human subjects should be used after approval of the experimental protocol by a local ethics committee.
- Acknowledgements
- Contributors: In acknowledgement section, name people for their contributions or their permission to reproduce their published material, to use their illustrations or provide information about them- try to fully name people who have helped from the conception of the idea to adoption of the hypothesis, to finalization of the study, etc., earnestly.Statement of financial support: Aside from the title page, state any financial or other relationships that might lead to a conflict of interest.
- Copyright
- After acceptance and publication; all ownership rights and Copyrights of the manuscript, passes to international journal of Medical Science and Discovery. Please complete copyright form and send via email to editor. <u>Download MSD Copyright</u> <u>Transfer and Author Consent Form</u>
- •
- This work is licensed under a Creative Commons Attribution-NonCommercial 4.0 International License.
- Copyright 2014: The Author(s); This is an open-access article distributed under the terms of the Creative Commons Attribution License (http://creativecommons.org/licenses/by/4.0), which permits unrestricted use, distribution, and reproduction in any medium, provided the original work is properly cited. All Rights reserved by international journal of Medical Science and Discovery.
- Disposal of material
- Once published, all draft copies of the manuscript, correspondence and artwork will be held at least for 6 months before disposal. Authors and Readers may find original PDF file of article on backup servers such as CLOKKS (https://www.clockss.org/)
- Digital Object Identifier DOI
- Once a manuscript is accepted for publication it will be provided with a registered DOI number following the acceptance decision. Manuscripts accepted for publication by the **MSD** will be published as ahead of print articles prior to the printing date of their scheduled issue. Corresponding author will be provided with a PDF Proof by the publisher once the production process of an accepted manuscript is over.

## **Instruction for Authors**

## Article Processing Charge

- MSD is a non-profit Scientific Journal Platform; however, it uses professional services such as Language Editing, DOI, domain and hosting, iThenticate Plagiarism or similarity detection Detection Software. All of these professional services are used for all the article processes and an inevitable cost arises with this.
- Unfortunately, like most open journals, fees of the publication with MSD are charged to Authors. Payment is under the responsibilities of corresponding Author(s). MSD does not charge any fee during the submission period. However, after the peer-review process, a non-refundable charge (100 USD) for each accepted manuscript must be paid by the author(s) via MSD's official PayPal account. An invoice will be sent for each accepted manuscript to corresponding author(s).
- Following with completion of payment procedure, the galey proof and acceptance letter of article will be send to authors for last check
- Preperation of articles in PDF and HTML format is covered by Lycia Press Inc. (press.lycians.com) and Article Processing Charges paids to Lycia Press Inc. (press.lycians.com)
- MSD revenue sources and Sponsorships
- All costs arising from the publications are covered by the Sponsor Companies and Article Processing Charges. Sponsorship request evaluates by the MSD Journal Management Board and the **sponsor company logos** will be included on the back page of printed magazine and in the sponsor section of journal website

	Article Processing Charge (APC)	Discount %
Regular	100 USD	
for Editorial Board Members	70 USD	30%
for Afiliated Institution Members	80 USD	20%

• **\*APC** not includes Proofreading Services fee. Editor in Chief may direct the corresponding Author to Lycia Press, Language Office for Proofreeading Service<u>lycians.com</u>

## References

- Committee on Publication Ethics (COPE). (2011, March 7). Code of Conduct and Best-Practice Guidelines for Journal Editors. Retrieved fromhttp://publicationethics.org/files/Code\_of\_conduct\_for\_journal\_editors\_Mar11.pdf
- World Association of Medical Editors (WAME). Principles of Transparency and Best Practice in Scholarly Publishing. http://www.wame.org/about/principles-of-transparency-and-best-practice

## Contents

Origin	al Articles	

Reconstruction of gluteal defects related to Nicolau Syndrome secondary to intramuscular injection of diclofenac sodium with negative pressure wound therapy followed by skin graft Omer Kokacya, Ibrahim Tabakan, Eyuphan Gencel, Cengiz Eser	270-4
A Retrospective Analysis on the Use of Algorithm for the Diagnosis of Mycobacterium Tuberculosis Huseyin Guducuoglu, Abdullah Bektas, Siddik Keskin, Cennet Ragbetli	275-9
Superficial Fungal Infections in Children Ayse Akbas, Fadime Kilinc, Ibrahim Yakut, Ahmet Metin	280-5
Case Reports	

**Pregnancy outcome of a case with Swyer syndrome after bilateral gonadectomy and adjuvant chemotherapy 286-9** Cenk Gezer, Atalay Ekin, Alkim Gulsah Sahingoz, Ulas Solmaz, Tugba Karadeniz, Sevil Sayhan, Mehmet Ozeren

Primary small B cell non-Hodgkin Lymphoma of the Lacrimal Sac Upon Chronic Dacryocystitis290-5Murat Gumussoy, Sinan Uluyol, Ulku Kucuk, Gokhan Kurtoglu, Tolga Kandogan, İbrahim Cukurova290-5



Medical Science and Discovery 2016; 3(7):270-4

Original Article

Doi: 10.17546/msd.46783

## Reconstruction of gluteal defects related to Nicolau Syndrome secondary to intramuscular injection of diclofenac sodium with negative pressure wound therapy followed by skin graft

Omer Kokacya<sup>1\*</sup>, Ibrahim Tabakan<sup>2</sup>, Eyuphan Gencel<sup>2</sup>, Cengiz Eser<sup>2</sup>

## Abstract

**Objective:** Nicolau syndrome, synonymously livedo-like dermatitis or embolia cutis medicamentosa is a rare complication of drug injection leading to locoregional necrosis of the skin, adipose and muscular tissue. Underlying physiopathology is not well understood and there is no standart guideline for its management. However, after the demarcation of necrosis, debridement and for large wounds reconstruction is mandatory. Even though vast majority of the Nicolau syndrome cases were reported by other disciplines but the plastic surgery, there may be further need for reconstructive procedures for wound closure.

**Material and Methods:** Present study included eight patients admitted to our wound care center for necrosis at the gluteal region after intramuscular injection of diclofenac sodium who were treated with debridement, negative pressure wound therapy and skin grafts. Patients' ages, sexes, body mass indexes, underlying diseases were documented. Sizes of the lesions were measured. Injection, hospitalization, skin graft operation and discharge dates were recorded.

**Results:** All the wounds healed uneventfully but with depressed scars. Mean duration of hospitalization was 23.5 (range, 15-34) days.

**Conclusion:** In the present article, we reported that even if the hospitalization time is longer and cosmetic result is poorer, skin grafting after sufficient times of negative presure wound therapy administration is a reliable method. We do not recommend this method as the first choice but if there is not adequate adjacent soft tissue for harvesting flaps or if a suitable perforator vessel is not found for peforator flap harvest, this reliable method should be kept in mind.

Key Words: Nicolau syndrome; Diclofenac, Gluteal defect; Negative pressure wound therapy; Skin graft

## Introduction

Nicolau syndrome, synonymously livedo-like dermatitis or embolia cutis medicamentosa is a rare complication of drug injection leading to locoregional necrosis of the skin, adipose and muscular tissue. It was first described by Freuhdenthal (1) in 1924 and Nicolau (2) in 1925 after intramuscular injection of bismuth salt for the treatment of syphilis.

Nicolau syndrome has been reported after injection of many other drugs such as non-steroidal antiinflammatory drugs (3, 4), benzathine penicillin (5), buprenorphine (6), bortezomib (7), hyaluronic acid (8), oxytocin (9), glatiramer acetate (10), glucocorticoid (11), vitamin K (12), pneumococcal conjugate vaccine (13) and other vaccines (14). It may be seen following intramuscular (3-5, 9, 12), subcutaneous (7, 10, 14) intraarticular (11), intraarterial, intravenous, failed extravascular injections (6), intradermal mesotherapy (15) and sclerotherapy (16) applications.

Even though vast majority of the Nicolau syndrome cases were reported by other disciplines but the plastic surgery, there may be further need for reconstructive procedures for wound closure.

In the present study, the authors reported eight cases of gluteal skin defects due to Nicolau syndrome secondary to intramuscular injection of diclofenac sodium, which were treated with surgical debridement, negative pressure wound therapy and skin grafts. Treatment methods are discussed.



Received 16-05-2016 Accepted 22-06-2016 Available Online 15-07-2016

<sup>1</sup> Dr. Ersin Arslan Training and Research Hospital, Dept. of Plastic Reconstructive and Aesthetic Surgery, Gaziantep, Turkey

<sup>2</sup> Cukurova University Faculty of Medicine, Dept. of Plastic Reconstructive and Aesthetic Surgery, Adana, Turkey

<sup>\*</sup> Corresponding Author: Omer Kokacya E-mail: kokacya@yahoo.com Phone: +903422210700

#### **Material and Methods**

The study included 8 patients admitted to our wound care center between April 2015 and April 2016 for necrosis at the gluteal region after intramuscular injection of diclofenac sodium who were treated with debridement, negative pressure wound therapy and skin grafts.

All patients were admitted to our clinic after demarcation of necrosis. If the demarcation of necrosis was not complete at the initial examination, the patients were followed up at outpatient clinic and they were hospitalized when the demarcations processes were complete.

For seven patients included in the study, sharp debridement was performed at the admission within the patient's bedside without need for local anesthesia and wound swab culture was obtained. In figure 1A and 1B, patient no:2 at the admission and just after sharp debridement, respectively are seen.

Then negative pressure wound therapy (Genadyne XLR8, Genadyne Biotechnologies, Great Neck, NY, USA) was administered and dressing was changed at 3 days intervals. When necessary, debridement was performed at every dressing change. One patient's (patient no:8) wound was debrided at another hospital and he was referred to our clinic for wound closure. After wound swab culture was obtained, negative pressure wound therapy was administered without need for debridement.

Wound swab cultures were repeated at every second dressing change. Patients with pathogen-positive culture results were given antibiotics chosen on the basis of the antibiogram results. Patients with pathogen-negative culture results were not given any antibiotics.

After leakage was stopped, necrotic tissues were removed and cavity was filled, split thickness skin grafts were used to cover the wounds. Operations were performed under spinal anesthesia. Patients were followed up at prone position with strict immobilization at postoperative 3days.

Patients' ages, sexes, body mass indexes underlying diseases were documented. Sizes of the lesions were Injection, hospitalization, skin graft measured. operation and discharge dates were recorded

#### Results

Demographic and clinical characteristics of patients included in the study are presented in Table 1. Mean age was 63.5 (range, 48-75). Mean BMI was 34.5 (range 23-45). Mean wound size (cm2) was 109 (range, 35-270). Time intervals between injection, hospitalization, skin graft operation and discharge are presented in Table 2.

Figure 1: Patient no:2 A. at the admission B. just after sharp debridement

Mean time interval between injection and hospitalization was 16 (range, 7-35) days. Mean time interval between hospitalization and skin graft operation was 14 (range, 9-21) days. Mean time interval between skin graft operation and discharge was 9.4 (range, 6-13) days. Mean duration of hospitalization was 23.5 (range, 15-34) days

In Figure 2A patient no:8 at the admission is seen. Figure 2B shows the same patient after 14 days of negative pressure wound therapy and just before the skin graft operation. Figure 2C shows the same patient at postoperative 24th day of skin grafting operation

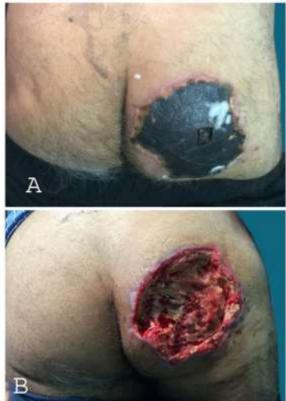

Patient	Sex	Age	BMI	Comorbidities	Wound size	Wound size
no					(cm x cm)	$(cm^2)$
1	Female	72	34	Essential hypertension	8x7	56
				Diabetes mellitus		
2	Male	73	24	Monoparesis	14x15	210
3	Female	62	38		12x9	108
4	Female	54	45	Chronic osreoarthritis	6X11	66
5	Female	58	42	Diabetes mellitus	6X9	54
6	Female	48	37	Diabetes mellitus	10X7	70
7	Female	75	33	Essential hypertension	5X7	35
8	Male	66	23	Primary lung cancer	18X15	270

doi

Table 2. Time intervals between injection, hospitalization, skin graft operation and discharge

Patient	Time interval between	Time interval between	Time interval between	Inpatient days
no	injection and	hospitalization and skin	skin graft operation and	
	hospitalization (days)	graft operation (days)	discharge (days)	
1	9	12	9	21
2	23	21	12	33
3	15	9	8	17
4	13	21	13	34
5	7	12	7	19
6	16	9	6	15
7	12	15	9	24
8	35	14	11	25

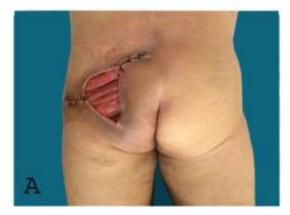

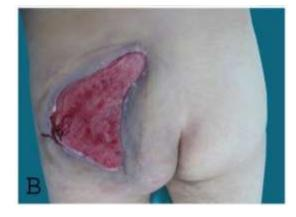

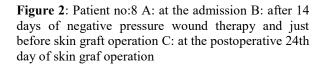

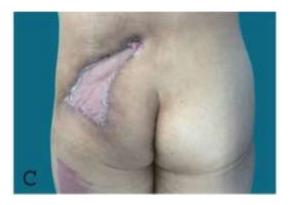

#### Discussion

The actual physiopathology of Nicolau syndrome is not clear. It is presumed to be the result of direct damage, occlusion or indirect damage of an end-artery at the injection site. Most commonly hypothized two mechanisms are direct end-artery damage with injection needle and vasospasm as a result of periarterial injection. Other one is vascular rupture due to perivascular inflammation from a cytotoxic reaction to the drug. Embolic occlusion may be the result of inadvetently intra-arterially injected drug or perivascularly injected lipophilic drugs may penetrate the blood vessels and induce occlusion(4).

Non-steroidal anti-inflammatory drugs inhibit the enzyme cyclooxygenase, preventing thus the synthesis of prostaglandin, consequently inducing vasospasm and restriction of local circulation may contribute locoregional tissue necrosis(17). Diclofenac is one of the most commonly reported Nicolau syndrome causing drugs(18).

Regardless of the drug used and underlying physiopathology, once Nicolau syndrome developed, there is no spesific conservative treatment before the demarcation of necrotic area. In most cases pain control, antibiotics and dressings may help. Steroids, anticoagulants and vasoactive agents have been emphasized for regression of livedoid lesions but tissue damage has not been reversible(19).

Ergul et.al.'s case report of a pediatrics patient claims that hyperbaric oxygen therapy with vasoactive agents started within the 24 hours of the Nicolau syndrome diagnosis can prevent the development of necrosis and tissue loss(20).

After the demarcation of the necrotic area, necrotic tissue must be debrided and one must look for the ways of closing the wound. Small defects can be closed primarily and also can be left for secondary healing or treated with negative pressure wound closure systems. Best aesthetic results are obtained by primary closure. However, larger defects may not be closed by primary closure. For the reconstruction of larger defects graft or flap should be employed. In the study of Dadaci(3) et al with 17 patients, 4 of the defects were repaired with flaps following vacuum assisted wound therapy.

Mean hospitalization duration of these 4 patients is 11,8 (range, 10-12) and is shorter than our result. In the study by Kocman Et al. 5 patients were treated with immediate debridement and free style perforator based flaps. The time interval between debridement and wound closure operation is not seen in Kocman et al.'s study and this decreases the hospitalization time. There is no doubt that cosmetic results of flap reconstruction are superior than skin grafting as skin grafting results in depressed scars.

Before the definitive surgery, administering negative pressure wound therapy after drainage and debridement ensures the closure of pockets and contributes to healing by increasing wound granulation and blood flow(3). If there is not adequate adjacent soft tissue for harvesting flaps or if a suitable perforator vessel is not found for peforator flap harvest, closing the wound with skin grafting after sufficient times of negative pressure wound therapy administration is a reliable method.

#### Conclusion

doi

Nicolau syndrome is the ischemic necrosis of skin, adipose and muscular tissue following drug injection. It can be seen after any type of injection of any kind of physiopathology is not well drugs. Underlying understood and there is no standart guideline for its management. However, after the demarcation of debridement and for large wounds necrosis. reconstruction is mandatory. In the present article, we reported that even if the hospitalization time is longer and cosmetic result is poorer, skin grafting after sufficient times of negative pressure wound therapy administration is a reliable method. We do not recommend this method as the first choice but if there is not adequate adjacent soft tissue for harvesting flaps or if a suitable perforator vessel is not found for perforator flap harvest, this reliable methos should be considered.

**Conflict of Interest:** The authors declare no potential conflicts of interest with respect to the research, authorship, and/or publication of this article.

**Ethical issues:** All authors declare that originality of research/article etc... and ethical approval of research, and responsibilities of research against local ethics commission are under the authors responsibilities. The study was completed due to defined rules by the Local Ethics Commission guidelines and audits.

Aknowledgement: All of the authors have made substantial contributions to the conception and design of this study, to the acquisition of data, or to the analysis and interpretation of data; similarly, all of the authors contributed to the drafting of the article or critical revision for important intellectual content.

#### References

- 1. Freudenthal W. Lokales embolisches bismogenol-Exanthem. Arch Dermatol Syph. 1924;147:155-60.
- Nicolau S. Dermite livédoide et gangréneuse de la fesse, consécutive aux injections intra-musculaires, dans la syphilis. Ann mal vénér. 1925;20:321-9.
- Dadaci M, Altuntas Z, Ince B, Bilgen F, Tufekci O, Poyraz N. Nicolau syndrome after intramuscular injection of nonsteroidal anti-inflammatory drugs (NSAID). Bosn J Basic Med Sci. 2015;15(1):57-60.

- Kim SK, Kim TH, Lee KC. Nicolau syndrome after intramuscular injection: 3 cases. Arch Plast Surg. 2012;39(3):249-52.
- Noaparast M, Mirsharifi R, Elyasinia F, Parsaei R, Kondori H, Farifteh S. Nicolau syndrome after intramuscular benzathine penicillin injection. Iran J Med Sci. 2014;39(6):577-9.
- Wainstein L, Bernier C, Gerardin M, Bouquie R, Espitia O, Mussini JM, et al. Livedo-like dermatitis and necrotic lesions after high-dose buprenorphine injections: a national French survey. Br J Dermatol. 2015;172(5):1412-4.
- Almudimeegh A, Le Pelletier F, Dupin N. Nicolau syndrome secondary to subcutaneous Bortezomib injection. J Eur Acad Dermatol Venereol. 2016;30(2):348-50.
- 8. Andre P, Haneke E. Nicolau syndrome due to hyaluronic acid injections. J Cosmet Laser Ther. 2016:1-19.
- Seremet S, Turan E, Erdemir AT. Nicolau syndrome following intramuscular injection of oxytocin in pregnant women: report of two cases. Dermatol Online J. 2015;21(8).
- Zecca C, Mainetti C, Blum R, Gobbi C. Recurrent Nicolau syndrome associated with subcutaneous glatiramer acetate injection--a case report. BMC Neurol. 2015;15:249.
- McKinney C, Sharma N, Jerath RS. Livedoid dermatitis (Nicolau syndrome) following intra-articular glucocorticoid injection. J Clin Rheumatol. 2014;20(6):339-40.
- Koklu E, Sarici SU, Altun D, Erdeve O. Nicolau syndrome induced by intramuscular vitamin K in a premature newborn. Eur J Pediatr. 2009;168(12):1541-2.

- Alsuwaidi AR, Albawardi A, Khan NH, Souid AK. A 4month-old baby presenting with dermal necrotizing granulomatous giant cell reaction at the injection site of 13valent pneumococcal conjugate vaccine: a case report. J Med Case Rep. 2014;8:285.
- Tierce MLt, Schultz SM, Lanier BQ. Tissue loss with subcutaneous immunotherapy-Nicolau syndrome. J Allergy Clin Immunol Pract. 2016;4(1):154-5.
- Zaragoza J, Delaplace M, Benamara M, Esteve E. [A rare side effect of mesotherapy: Nicolau syndrome]. Ann Dermatol Venereol. 2013;140(11):713-7.
- Korkomaz J, Maatouk I, Moutran R, Helou J. Images in vascular medicine. Nicolau livedoid dermatitis occurring after sclerotherapy. Vasc Med. 2014;19(5):415-6.
- Ezzedine K, Vadoud-Seyedi J, Heenen M. Nicolau syndrome following diclofenac administration. British journal of dermatology. 2004;150(2):385-6.
- Kocman EA, Yasar FN, Kose AA, Cil Y, Karabagli Y, Cetin C. Freestyle Perforator-Based Fasciocutaneous Flap Reconstruction in Nicolau Syndrome-Related Tissue Necrosis. Indian J Surg. 2015;77(Suppl 3):1187-90.
- Corazza M, Capozzi O, Virgili A. Five cases of livedo-like dermatitis (Nicolau's syndrome) due to bismuth salts and various other non-steroidal anti-inflammatory drugs. Journal of the European Academy of Dermatology and Venereology. 2001;15(6):585-8.
- Ergul Y, Soydemir D, Tastan Y, Omeroglu RE. Does early hyperbaric oxygen therapy prevent extremity necrosis in Nicolau syndrome? Pediatr Int. 2012;54(3):e15-8.

Copyright © 2016 The Author(s); This is an open-access article distributed under the terms of the Creative Commons Attribution License (http://creativecommons.org/licenses/by/4.0), which permits unrestricted use, distribution, and reproduction in any medium, provided the original work is properly cited. All Rights reserved by international journal of Medical Science and Discovery.



Medical Science and Discovery 2016; 3(7):275-9

**Original Article** 

Doi: 10.17546/msd.27415

# A Retrospective Analysis on the Use of Algorithm for the Diagnosis of Mycobacterium Tuberculosis

Huseyin Guducuoglu<sup>1\*</sup>, Abdullah Bektas<sup>2</sup>, Sıddık Keskin<sup>3</sup>, Cennet Ragbetli<sup>1</sup>

## Abstract

**Objective:** The aim of this study was to investigate whether an algorithm has been used for the diagnosis of Mycobacterium tuberculosis samples over the last three years.

**Material and Methods:** A total of 1,036 samples collected between June 2010 and March 2013 were submitted to the laboratory for the diagnosis of Mycobacterium tuberculosis. The samples were studied using the Ehrlich-Ziehl-Neelsen (EZN) staining. Various culture methods such as Löwenstein-Jensen (LJ) medium-BacT/ALERT® 3D and the BD BACTEC<sup>TM</sup> MGIT<sup>TM</sup> 320 Mycobacteria Culture System were applied for 508 samples. Real-time Polymerase Chain Reaction (PCR) method was performed in 138 samples. In general, 2 or 3 samples were obtained from each patient for the diagnosis of acid-fast bacilli (AFB), whereas only one sample was obtained for culture.

**Results:** Of the EZN-positive samples, 30% were PCR-positive and 65% were culture-positive; of the culture-positive samples, 13% were PCR-positive and 54% were EZN-positive; of the PCR-positive samples, 21% were culture-positive and 43% were EZN-positive.

**Conclusion:** AFB and culture are likely to be inadequate for the determination of Mycobacterium tuberculosis. Therefore, PCR seems to be an essential need. However, the clinical table of the patient should also be considered to determine the need for PCR. Thus, an appropriate algorithm should be suggested for the diagnosis of Mycobacterium tuberculosis.

Key words: Mycobacterium tuberculosis, algorithm, EZN, culture, PCR

## Introduction

The classic laboratory approach to the diagnosis of mycobacterial infections involves the phenotypic characterization of colonies growing on Lowenstein-Jensen medium. The diagnostic methods used in the processing of sputum specimens in many laboratories are performed via algorithms. A combination of phenotypic and molecular assays is recommended for the rapid identification of mycobacteria, particularly for the identification of M. tuberculosis (1).

One of the common sputum smear microscopy is Ziehl-Neelsen, which is a fast and low-cost technique for detecting tuberculosis (TB) in high-incidence areas but has low sensitivity (2) and high specificity (3). In a study on culture, the concordance rate between the solid and liquid cultures was 92.8%.

No Mycobacterium isolates were detected in 0.4% of the cases in the liquid culture and no Mycobacterium isolates were detected in 6.8% of the cases in the solid culture (4). These results suggest that the Mycobacterium culture method exhibits high growth rates. Used as an advanced technique, PCR appears to be a promising method for the diagnosis of pulmonary tuberculosis, even in paucibacillary specimens. Simultaneous identification and faster results are additional advantages of this method (5).

Conventional bacteriological microscopy and culture are commonly used for the diagnosis of tuberculosis, particularly in developing countries. However, their limited sensitivity, specificity, and delayed results make this provision inadequate.

Received 09-06-2016 Accepted 28-06-2016 Available Online 15-07-2016

<sup>1</sup> Yüzüncü Yil University School of Medicine, Dept. of Medical Microbiology, Van

<sup>2</sup> Mustafa Kemalpaşa Government Hospital, Dept. of Medical Microbiology, Bursa

<sup>3</sup> Yüzüncü Yil University School of Medicine, Dept. of Biostatistics, Van

<sup>\*</sup> Corresponding Author: Huseyin Guducuoglu E-mail: hguducuoglu@hotmail.com Phone: +904322150474/6247

Despite the development of quicker and more sensitive novel diagnostic techniques, their complexity and high cost have limited their use in many poorresource countries. Due to the rapidly growing TB problem in these countries, there is an urgent need to assess promising alternative methodologies in settings with high disease prevalence (6).

In this study, we aimed to examine the relationships between EZN, culture and PCR and to investigate whether an algorithm has been used in the administration of these methods.

#### **Material and Methods**

A total of 1,036 samples collected between June 2010 and March 2013 were submitted to the laboratory for the diagnosis of Mycobacterium tuberculosis. The samples were studied using the EZN staining. For the diagnosis of AFB, 2 or 3 samples were obtained from each patient, whereas only one sample was obtained for culture. Various culture methods including Löwenstein-Jensen (LJ) medium-BacT/ALERT® 3D and the BD BACTEC<sup>TM</sup> MGIT<sup>TM</sup> 320 Mycobacteria Culture System were applied for 508 samples. Realtime PCR method (Artus M. tuberculosis PCR Kits, Qiagen) was performed in 138 samples.

## Results

In this study, the evaluations were based on the results obtained from 524 EZN, 499 culture, and 138 PCR analyses. Of positive results, 11 samples were positive both on EZN and culture, 4 were positive both on EZN and PCR, 1 was positive both on culture and PCR, and 2 were positive on all tests. Of negative results, 4 samples were negative both on EZN and culture, 1 was negative both on EZN and PCR, 1 was negative both on culture and PCR, and 66 were negative on all tests (Figure 1).

In the 20 AFB-positive samples, 13 were positive on culture and 6 were positive on PCR, 5 were negative on culture and 2 were negative on PCR, and no culture and PCR analyses were request for 2 and 13 samples, respectively (Figure 2).

In the 24 culture-positive samples, 13 were positive on EZN and 3 were positive on PCR, 10 were negative on EZN and 2 were negative on PCR, and no EZN and PCR analyses were request for 1 and 19 samples, respectively (Figure 2).

In the 14 PCR-positive samples, 6 were positive on EZN and 3 were positive on culture, 6 were negative on EZN and 6 were negative on culture, and no EZN and culture analyses were request for 2 and 5 samples, respectively (Figure 2).

dol

In total, of the EZN-positive samples, 30% were PCRpositive and 65% were culture-positive; of the culturepositive samples, 13% were PCR-positive and 54% were EZN-positive; of the PCR-positive samples, 21% were culture-positive and 43% were EZN-positive.

Statistically, all three tests (EZN, PCR, culture) were used in the evaluation of the samples. However, the numbers of the samples evaluated by each test differed from each other. Therefore, no statistical measures such as sensitivity, specificity, positive prediction value, and negative prediction value were used to evaluate the performance of each test. Moreover, considering that the significance of the difference among the rates would provide no valuable information regarding the performance of the tests, no comparison was performed for the resultant rates. On the other hand, since the primary aim of the study was to investigate whether the sequential order of the tests was appropriate and to develop an algorithm for the flow assay, no statistical test or comparison was performed throughout the study. This situation can be regarded as the limitation of the study and thus further studies are recommended to take this situation into account while establishing their research designs.

#### Discussion

Microscopic examination and culture remain the methods of choice for the diagnosis of TB and the guidance of therapeutic decisions. Nucleic acid amplification and line probe assays speed up the identification susceptibility testing and of mycobacteria in AFB smear positive specimens or in culture (7-9). In our study, PCR was not required for 13 out of the 20 samples positive on AFB and for 19 out of the 24 samples positive on culture (Figure 2). Based on these results, it is obvious that PCR can be ignored for the Mycobacteria diagnosed by EZN and culture. Therefore, clinicians are likely to determine the diagnostic tests based on their own needs and thus may prefer not to use a standard algorithm.

The conventional EZN method on direct smears for AFB is widely used and plays a key role in the diagnosis and also in the monitoring of treatment (10). Although easy to perform and specific, it lacks sensitivity, requiring 10,000 bacilli.mL-1 of sputum to become positive (12) with a sensitivity of 22% to 81% (10). Similarly, in a study conducted with EZN, the researchers found that the sensitivity and positive predictive values, in particular, were quite low (11). In our study, considering that culture is the gold standard, we found that almost half (10 out of 24) of the culture-positive samples were negative on EZN (Figure 2).

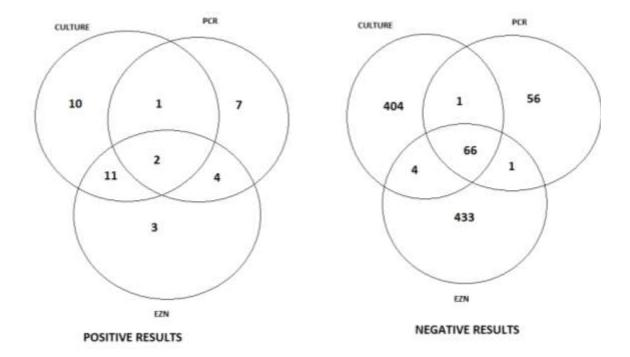

dol

Figure 1: Combination of positive and negative results.

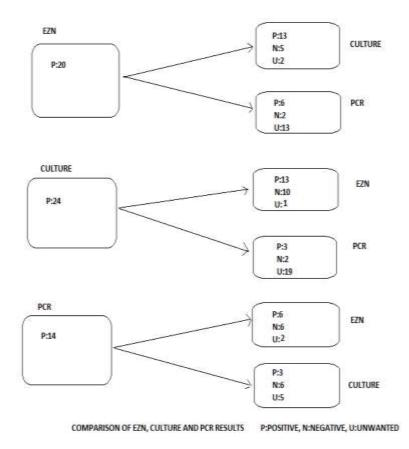

Figure 2: Comparison of EZN, Culture and PCR results [P: Positive, N: Negative, U: Unwanted (no request)]

Besides, Mycobacterial culture is the gold standard method for the detection of tubercle bacilli (70% to 80%), but it is time-consuming and requires specialized safety procedures and must be performed in a biosafety level 3 facility (10,11). It can detect 100 bacilli.mL-1 of sputum in comparison with 5,000-10,000 bacilli.mL-1 needed for microscopy. Following decontamination and liquefaction procedures, sputum samples are inoculated and incubated for morphological growth, which usually occurs after several weeks of incubation (12). As proposed by the algorithm, the samples can be evaluated using a sequential order of EZN, culture, and, if suitable laboratory conditions are available, PCR. In our study, the EZN was followed by culture, and the algorithm was established based on 524 EZN, 499 culture, and 138 analyses (Figure 1). At present, a number of elaborate culture systems are available commercially. Culture methods available today are sufficient to permit laboratories to develop an that is optimal for patients algorithm and administrative needs (13).

In a previous study, the responses obtained from 21 TB reference laboratories were reported. In 17 of the laboratories, the algorithms used to diagnose pediatric and adult TB patients did not differ, whereas four laboratories reported the use of extra tests for children. Most of the primary samples were subjected to smear microscopy, resulting in a 3.3% positivity rate. Culture was more often positive in non-respiratory samples than in respiratory samples. The sensitivity of molecular tests was significantly higher in smearpositive samples than in smear-negative samples (14). In this study, an algorithm was applied for all the samples sent to the laboratory. Respiratory and nonrespiratory sensitivity of the culture can vary in the examples. PCR sensitivity of smear positive samples is higher. In our study, the rate of positive samples was higher than the negative samples on EZN. However, since PCR was not required in all positive samples, reliable results were not obtained at the end of the study. In addition, the rate of culture-positive samples among EZN-positive samples is high. Moreover, culture was required in most of the samples that required EZN.

Tuberculosis is globally controlled by low sensitive conventional diagnostic assays. The current gold standard for the diagnosis of tuberculosis is the combination of culture and clinical diagnosis. For rapid diagnosis of Mycobacterium tuberculosis, highly specific and sensitive assays are performed. Nucleicacid amplification tests (NATs) support rapid diagnosis of TB, particularly in reference laboratories. Therefore, in addition to conventional diagnosis tests, which are time-consuming and labor-intensive and also insufficient for species-level identification, new solutions are required for the problems in routine diagnostic applications for tuberculosis (15).

#### Medical Science and Discovery, 2016; 3(6):275-9

#### Conclusion

dol

The results revealed that the samples positive on EZN are not necessarily positive on culture and PCR. Moreover, culture is the gold standard for confirming the diagnosis of Mycobacteria regardless of the positivity on EZN. PCR is a rapid diagnostic test which can be used for identifying the clinical status of the suspected cases. For this reason, the implementation of an algorithm can reduce the duration of diagnosis and also produce more randomized results. On the other hand, ignoring the algorithm and not performing the basic diagnostics steps may lead to serious diagnostic problems as well as loss of time and money.

**Conflict of Interest:** The authors declare no potential conflicts of interest with respect to the research, authorship, and/or publication of this article.

**Ethical issues:** All Authors declare that Originality of research/article etc... and ethical approval of research, and responsibilities of research against local ethics commission are under the Authors responsibilities. The study was completed due to defined rules by the Local Ethics Commission guidelines and audits.

#### Aknowledgement: None

#### References

- Winn WC, Allen SD, Janda WM, Koneman EW, Procop GW, Schreckenberger, Woods, GL (). In Koneman, editor. Color atlas and text book of diagnostic microbiology. 6. ed. Philadelphia: Lippincott Williams and Wilkins Press 2006, 1071–7.
- Uddin MK, Chowdhury MR, Ahmed S. Comparison of direct versus concentrated smear microscopy in detection of pulmonary tuberculosis. B.M.C. Res. Notes 2013;6:291.
- Hooja S, Pal N, Malhotra B, Goyal S, Kumar V, Vyas L. Comparison of Ziehl Neelsen & Auramine O staining methods on direct and concentrated smears in clinical specimens. Indian J Tuberc 2011;58:72-76.
- Runa F, Yasmin M, Hoq MM, Begum J, Rahman AS, Ahsan CR. Molecular versus conventional methods: clinical evaluation of different methods for the diagnosis of tuberculosis in Bangladesh. J Microbiol Immunol Infect 2011;44:101-105.
- Park SH, Kim CK, Jeong HR, Son H, Kim SH, Park MS. Evaluation and comparison of molecular and conventional diagnostic tests for detecting tuberculosis in Korea, 2013. Osong Public Health Res Perspect 2014;5:3-7.
- Lima SS, Clemente WT, Palaci M, Rosa RV, Antunes CM, Serufo JC. Conventional and molecular techniques in the diagnosis of pulmonary tuberculosis: a comparative study. J Bras Pneumol 2008;34:1056-1062.

dol

- Githui WA. Laboratory methods for diagnosis and detection of drug resistant Mycobacterium tuberculosis complex with reference to developing countries: a review. East Afr Med J 2002;79:242-248.
- Truffot-Pernot C, Veziris N. Bacteriological tests for tuberculosis. Rev Mal Respir 2011; 28:1034-1047.
- Veziris N. Bacteriological diagnosis of tuberculosis. Rev Prat 2012;62:490-492.
- Derese Y, Hailu E, Assefa T. Comparison of PCR with standard culture of fine needle aspiration samples in the diagnosis of tuberculosis lymphadenitis. J Infect Dev Ctries 2012;6:53-57.
- Karadag A, Usta E, Bilgin K, Guney AK, Eroglu C, Gunaydin M. Comparison of Culture, Real-Time DNA Amplification Assay and Ehrlich-Ziehl-Neelsen for Detection of Mycobacterium tuberculosis. Balkan Med J 2013;30:13-15.

- Palomino JC (). Nonconventional and new methods in the diagnosis of tuberculosis: feasibility and applicability in the field. Eur Respir J 2005;26:339-350.
- Baylan O. Culture based diagnostic methods for tuberculosis. Mikrobiyol Bul 2005;39(1):107-24.
- Sanchini A, Fiebig L, Drobniewski F, Haas W, Richter E, Katalinic-Jankovic V, Pimkina E, Skenders G, Cirillo DM. European Reference Laboratory Network for TB Members, Balabanova Y. Laboratory diagnosis of paediatric tuberculosis in the European Union/European Economic Area: analysis of routine laboratory data, 2007 to 2011. Euro Surveill 2014;19(11).
- Ozyurt M. Use of molecular techniques in the diagnosis of pulmonary and extrapulmonary tuberculosis. Mikrobiyol Bul 2012;46(2):319-31.

Copyright © 2016 The Author(s); This is an open-access article distributed under the terms of the Creative Commons Attribution License (http://creativecommons.org/licenses/by/4.0), which permits unrestricted use, distribution, and reproduction in any medium, provided the original work is properly cited. All Rights reserved by international journal of Medical Science and Discovery.



Medical Science and Discovery 2016; 3(7):280-5

## Original Article

Doi: 10.17546/msd.77042

## Superficial fungal infections in children

Ayse Akbas<sup>1\*</sup>, Fadime Kilinc<sup>1</sup>, Halil Ibrahim Yakut<sup>2</sup>, Ahmet Metin<sup>3</sup>

#### Abstract

**Objective:** This study was performed to determine the prevalence and the demographic characteristics of patients, who were diagnosed with superficial fungal infection at the dermatology department of two centers, and compare their epidemiologic data to those reported in the literature.

**Material and Method:** Files of 20716 children, between 0 and 16 years of age, who presented to the Dermatology Outpatient Clinic between 2011 and 2015, were investigated retrospectively. Of these, 518 children, diagnosed with superficial fungal infection, were assessed with respect to age, gender, presence of systemic disease and demographics. The diagnosis and the laboratory investigations performed were recorded

**Results:** There were 251 girls (48%) and 267 boys (52%), diagnosed with superficial fungal infection. Eight types of superficial fungal infection were detected in 518 patients (2.5%). Assessment by age group revealed the following: 8.4% of the infection were observed between 0 and 2 years of age (n=44), 16.9% were observed (n=88) between 3 and 5 years of age, 34.9% were observed (n=181) between 6 and 11 years of age and 39.5% were observed between 11 and 16 years of age (n=205). *Tinea corporis* (26%, n=136) and *Pityriasis Versicolor* (19%, n=99), *Candidiasis* (17%, n=86) and *Tinea Pedis* (14%, n=72) were the most commonly detected ones.

**Conclusion:** Superficial fungal infections occur less in children, promptness is important in the diagnosis and treatment due to potentially permanent complications. In addition, with respect to preventive medicine, being aware of the factors that would reduce transmission would prevent occurrence of complications.

Keywords: superficial fungal infection, children, prevalence

#### Introduction

Superficial fungal infections (SFI) are common among children's skin disorders. 7-15% of the pediatric clinical manifestations result from SFI. The factors frequently include the Trichophyton, Microsporum and Epidermophyton species and they are transmitted via skin contact from humans, animals and the soil. The clinical course is determined by the host's immune response, localization and the type of the fungus (1) .The distribution of the factors may vary depending on the country, geographic region, the climate and the living conditions. To avoid complications such as cicatricial alopecia and nail dystrophy, early diagnosis and onset of treatment is important. Factors that would reduce or prevent transmission should be known; and this is significant for preventive medicine (2). There is limited number of studies on pediatric SFI. In this study, we retrospectively investigated the incidence and distribution of pediatric cases, diagnosed with SFI.

## **Material and Methods**

Files of 20716 children, between 0 and 16 years of age, who presented to the Dermatology Outpatient Clinics of Ankara Pediatric Health and Diseases Hematology Oncology Training and Research Hospital and Ankara Ataturk Training and Research Hospital between 2011 and 2015, were investigated retrospectively. Of these, 518 children, diagnosed with SFI, were evaluated with respect to age, gender, presence of systemic disease and demographics. The diagnosis and the laboratory investigations performed were recorded. Patients were grouped by demographic data and diagnosis.

It was approved by the local ethics committee before start of the study. All patients were diagnosed by examination findings and fungal screening using a direct microscope with 10% KOH, to assist in diagnosis. Culture could not be conducted due to the difficulty of the procedure.



Received 16-06-2016 Accepted 01-07-2016 Available Online 15-07-2016

<sup>1</sup> Dept of Dermatology, Ministry of Health Atatürk Training and Research Hospital, Ankara, Turkey

<sup>2</sup> Dept. of Pediatric Dermatology, Ministry of Health Ankara Child Health and Diseases Hematology Oncology Education and Research Hospital, Ankara, Tukey

<sup>3</sup> Dept of Dermatology, School of Medicine, Yıldırım Beyazıt University, Ankara, Turkey

<sup>\*</sup> Corresponding Author: Ayse Akbas E-mail: ayseakbas62@ gmail.com Phone: +903122171709

Patients were investigated under 4 categories to compare distribution by demographic data and diagnosis: between 0 and 2 years (infantile), between 3 and 5 years (pre-school), 6 and 11 years (school) and between 12 and 16 years (adolescence).

Statistical analyses were performed with SPSS Version-20; comparison of the categorical variables was done with Fisher Cross Table statistics and for determining statistical significance, Chi-square test was used. P <0.05 was considered significant. % was used for summarizing data

#### Results

Among patients, diagnosed with SFI, 251 were females (48%) and 267 were males (52%). The male to female ratio was 1.08.

Eight types of SFIs were detected in 518 patients (2.5%). Among SFIs, *Tinea Corporis* (26%, n=136) and *Pityriasis Versicolor* (19%, n=99), *Candidiasis* (17%, n=86) and *Tinea Pedis* (14%, n=72) were the most commonly detected ones.

Assessment by gender revealed the following: 8.4% of the infection were observed between 0 and 2 years of age (n=44), 16.9% were observed (n=88) between 3 and 5 years of age, 34.9% were observed (n=181) between 6 and 11 years of age and 39.5% were observed between 11 and 16 years of age (n=205). Distribution by age group is shown in Table 2.

Investigation of the presence of the concomitant disease in children with SFI revealed different skin diseases at a rate of 2.3% (n=12) and non-skin diseases at a rate of 4.4% (n=23) (Table 3).

**Table 1:** The most common superficial fungal infection by gender in children. \* Percentage indicates the rate of he diseases by gender

The Diseases	Girl	%	Boy	%	Total
T. Corporis	54	40	82	60	136
P. Versicolor	52	53	47	47	99
Candidiasis	54	63	32	37	86
T.Pedis	27	38	45	62	72
T. Capitis	25	43	33	57	58
Onychomycosis	29	62	18	38	47
T.İngunalis	10	53	9	47	19
T. Manum	-	-	1	100	1
Total	251	48	267	52	518

Diseases	Number of	Overall	In the	0-2 y		3-5y		6-11y		12-16y	
Diseases	Patients	%	Group	Ν	%	Ν	%	Ν	%	Ν	%
T.corporis	136	0,66	26	4	9	20	23	65	36	47	23
P.versicolor	99	0,48	19	3	7	5	6	17	9	74	36
Candidiasis	86	0,42	17	20	45	26	29	25	14	15	7
T.pedis	72	0,35	14	2	5	6	7	28	16	36	18
T.capitis	58	0,28	11	6	13	21	24	26	14	5	2
Onychomycosis	47	0,23	9	7	16	7	8	8	19	19	8
T.ingunalis	19	0,09	4	2	5	3	3	6	3	8	4
T.manum	1	0,005	-	-	-	-	-	-	-	1	1
Total	518	2,5	100	44	10	88	100	181	100	205	100

#### Table 2: Distribution by age group

Diseases	<b>Concomitant Disease</b>	Number of Patients
	Obesity	1
	Down Syndrom	1
Onychonomycosis	Paronychia	1
	T. Pedis	1
	Hyperhidrosis	1
	Acne	3
	Elevated Liver Enzymes	1
T.Pedis	Asthma	2
T.Peals	Cerebral Infact	1
	Kidney Abnormality	1
	Hypothyroidism	1
T. Consistion	Seborheic Dermatitis	2
T. Capitis	Acne	1
T. C	Hypothyroidism	1
T. Corporis	Osteoporosis	1
T. Faciei	Milk Allergy	1
T. Manum	Epilepsy	1
	Anemia	1
	FMF	1
P. Versicolor	Osteporosis	1
P. Versicolor	Allergic Rhinitis	1
	Diabetes Mellitus	1
	Growth Retardation	1
	Congenital Cardiac Disease	2
	Frequent Urinary Infection	1
C 1: 1: ·	Hyperactivity	1
Candidiasis	Degenerative Cerebral Disease	1
	Dermatitis	2
	Pyoderma	1

doi

#### Table 3: Presence of concomitant disease in children with superficial fungal infection

## Discussion

In children, SFI is not observed as commonly as in adults; but it has been gradually increasing and becoming remarkable over time due to its complications. Its pediatric incidence varies depending on the populations, geographic regions and different climatic conditions (3,4,5,6).

The rates were as follows: 13.4% in Ethiopia (7), 16.3% in Egypt (3) 2.3% in Switzerland (8), 35% in Nigeria (9), 4.65% in India (6), 6.7% in Kuwait (4). In our country, the rates vary between 3.8 and 6% in studies on SFI (10-12). In this retrospective study we performed in 20716 pediatric patients, we detected the incidence of SFI as 2.5%. These differences may result from environmental, geographic, hygienic differences and the number of patients. Karaca et al. detected that SFI was most common between the age of 5 and 12 (50%) (13).

In our study, we most commonly observed *T. Corporis*. *T. Corporis* involves the dermatophyte infection of the regions other than the groins, palms, and soles. In children, it is transmitted via pets and in the rural area, it is transmitted via bovine or ovine animals. When it manifests on the face, it is called tinea facialis (14, 15).

In Nigeria, the ratio was reported to be 0.06% and in the trial by Ertas et al involving 51 cases, the ratio was reported to be 7.8% (9,16). In this study, we found t. corporis at a ratio of 26% in 136 children in total with 5 occurring on the face.

Pityriasis Versicolor is a yeast infection of the stratum corneum in the regions where sebaceous glands are located on the epidermis, which is caused by Malassezia furfur. It occurs as hypoor hyperpigmented macula on different parts of the body in varying size in hot and humid climate. It involves the face uncommonly (15,17). While Nanda et al (4) reported a ratio of 0.62% and Oke et al (9) reported a ratio of 4.4%, in our country Seraslan et al (10) detected a ratio of 5.4%, Tamer et al (12) detected a ratio of 0.09% and Kavak et al reported a ratio of 2.5% (18) and they all declared that the disease increased with age. In similarity to the trial by Ertas et al, we detected an overall ratio of 0.48% and 19% in 518 children (16). The increase observed with the increasing age was statistically significant.

The higher incidence during adolescence may be attributed to hormonal causes.

Candidiasis is a fungal infection that is caused by Candida Albicans. In our study, its incidence ranked third among others. Candida, detected in 2-5% of the healthful babies, is present at a high ratio in oral flora and folds of the skin. The disease occurs as a result of physical irritation such as moisture, heat, friction, alkaline pH and diabetes, collagen tissue disorder, malignancy, severe infections, immunocompromising diseases, and presence of systemic predisposition such as AIDS (14,17,19). The prevalence of oral candidiasis varies between 00.1 and 37 (4, 14,20,21 ). In our country, Yilmaz et al reported the ratio as 10% below 2 years of age and Kose et al detected the ratio as 7.7% (22, 23).In our study, only 4 among 86 patients had oral Candidiasis and 6 had vaginal Candidiasis. While oral Candidiasis is not observed commonly in children, the low rate we detected in our study may be associated with the fact that this disease was solved by the parents, primary care physicians and pediatricians. In the study by Koksal et al. performed in children between 2 and 15 years of age, Candidiasis was reported at a ratio of 1% while Ertas et al detected a ratio of 15.8% (16,24,). In our study, among all other diseases, Candidiasis was reported at a ratio of 0.42% and among fungal diseases, it was detected at a ratio of 17%. More than half were between 0 and 5 years of age.

T. pedis is reported between 1.3% and 2.3% and at a higher rate during adolescence. It was detected at a rate of 2.5% in a Spanish study (25); in a screening, performed in 7158 children between 6 and 14 years of age in Istanbul, the rate was detected to be 0.15 for T.Pedis (26); Balci et al reported a rate of 0.05 for T.Pedis in a screening of 8122 children (27). İnanir et al detected T. Pedis in 0.5 of 785 children (28). In our country, the rates in other studies range between 4.6 and 2.6% (11,18). In our study, we detected an overall rate of 0.35% in 72 children and a rate of 14% in the group for T. Pedis, similar to Tekin et al (29). These different ratios in the studies may be related to the fact that the studies were performed for the purpose of screening or to the examination of the patients, who presented to the clinic due to complaints.

In children, *T. Capitis* is a common dermatophyte infection (11,12). It is common in children between 2 and 10 years of age before puberty. In kerion forms, scar tissue may develop and lead to alopecia and represent a cosmetic issue for the individual (2,11). Contact with animals, poor hygiene conditions facilitate the occurrence of the disease. Based on the reports by the WHO, t. capitis has a rate of 7-13% and differs by the geographic region (30). In children, it occurs at a rate of 1% (30). The rate ranges between 0.07 and 08% in Turkish studies (3,12,14,24). In the foreign literature, the rates were as follows: 0.23% in

Spain, 26.9-62.5% in Nigeria, 68% in India and 78% in Egypt (3, 6, 9, 29). These results show that it is correlated with the level of development of countries. Ertas et al reported the *t. capitis* ratio to be 35.4 (16). Balci et al detected a t. capitis ratio of 0.03 in their screening involving 8122 students (27). In our trial, we detected an overall ratio of 0.28%, 11% among the SFIs, 24% between 3 and 5 years and at a higher ratio in males. Koksal et al reported a ratio of 54% between 2 and 15 years and at a higher ratio among males, similar to us(24).

Onychomycosis is the fungal infection of the nails and represents 20% of all nail diseases. It was reported at a rate of 0.2-2.6% (14). In children, the structural differences of the nail plaque or excessive exposure to recurrent traumas may represent an effective barrier for colonization of the fungal agents and this may explain why it is reported at a lower rate relative to adults (15,17,31). However thumb sucking habits, irritation caused by the saliva, and use of pools create a quite appropriate environment for fungus growth. Down syndrome, HIV infection, long term use of cortisone, presence of previous tinea pedis and tinea capitis are among the other risk factors (17). In our study, one of our patients had Down syndrome. The disease is caused by dermatophytes, yeast or mold. Mostly hands are involved in pre-school children and feet are involved at older ages (14,32). Early diagnosis and treatment is important in eliminating the source of the infection and avoiding nail dystrophy (2). Gupta et al found the ratio of onychomycosis was 0.44% (35) below 18 years and the ratio was 0.02% in the study reported by Philpot et al (33). Oke et al reported a ratio of 0.8% for onychomycosis while Sobjanek et al detected a ratio of 9.7 in a screening performed in 1588 children below 16 years in Poland (9, 34). Hapcioglu et al reported onychomycosis at the highest ratio (3.3%) (26). In this study in 23235 children between 7 and 14 years, the ratio was detected to be 0.01% (26). The ratios were between 0.10 and 3% in the other studies in Turkey (12,13,26,28,31). Balci et al detected onychomycosis in a pediaric screening involving 8122 children between 5 and 16 years of age (0.018) (35). Ertas et al told a ratio of 17.8% (16). In this study, we detected an overall ratio of onychomycosis of 0.23%; the ratio was 9% among the fungal infections and the condition was most common between 12 and 16 years and occurred more among girls.

*Tinea Ingunalis (Tinea cruris)*: It is more common in males. It manifests as an itchy plaque with a sharp edge, located laterally or bilaterally in the genitocrurale region (inner part of the femurs), which expands slowly (19). While Ertas et al reported only one case, we had 19 cases in our study (16).

Tinea Manum was present in only one case.

Atopic system predisposes the individual to transmission of the infection. While hypersensitivity to 283

the factors aggravates the infection, suppressed or deficient cellular immunity leads to chronic diffuse and refractory clinical courses (1). In our trial, we detected the systemic diseases such as asthma, allergy history, chronic infections, liver dysfunction, renal disease and epilepsy at a rate of 4.4% in 23 cases. In addition, history of drug use in relation to these diseases may have facilitated occurrence of SFI and complicated recovery.

As can be seen in Table 3, the presence of systemic diseases including congenital cardiac disease, frequent urinary infection, chronic dermatitis, degenerative brain disease facilitate the development fungal infections. Socio-economic status, malnutrition, poor hygiene also affect the pattern of the skin diseases.

#### **Conclusion:**

Fungal diseases of childhood differ from those in adults with respect to type, distribution and incidence. While there are many studies in this age group, the results are not very satisfactory. If left untreated, some fungal infections can lead to permanent hair loss and nail dystrophies and impair quality of life. Different from the other studies in our country, this study involved a large series, which could provide a more accurate view on the incidence of the diseases. We believe that our study could initiate future studies and be helpful in preventive medicine.

**Conflict of Interest:** The authors declare no potential conflicts of interest with respect to the research, authorship, and/or publication of this article.

**Ethical issues:** All Authors declare that originality of research/article etc... and ethical approval of research, and responsibilities of research against local ethics commission are under the authors responsibilities. The study was completed due to defined rules by the Local Ethics Commission guidelines and audits.

#### Aknowledgement: None

#### References

- Uksal U, Ferahbas A. Dermatomycosis in childhood. Turkiye Klinikleri J Pediatr Sci 2005;1(4):33-6.
- Gul U. Superficial dermatophyte infections. Ankara Med J 2014; 14(3):107-113.
- 3-Mostafa FF, Hassan AAH, Soliman MI, et al. Prevalence of skin diseases among infants and children in Al Sharqia Governorate. Egypt Egyptian Dermatology Online Journal. 2012; 8 (1):4.
- Nanda A, Al-Hasawi F, Alsaleh QA. A prospective survey of pediatric dermatology clinic patients in Kuwait. An analysis of 10,000 cases. Pediatr Dermatol 1999; 16:6-10.

- Fung WK, Lo KK. Prevalence of skin disease among school children and adolescents in a student health service center in Hong Kong. Pediatr Dermatol 2000;17:440-6.
- Sardana K, Mahajan S, Sarkar R. The spectrum of skin disease among Indian. Pediatr Dermatol 2009;26 (1):6-13.
- Figueroa JI, Fuller LC, Abraha A, et al. The prevalence of skin disease among school children in rural Ethiopia--a preliminary assessment of dermatologic needs. Pediatr Dermatol 1996;13 (5):378-81.
- Wenk C, Itin PH. Epidemiology of pediatric dermatology and allergology in the region of Aargau, Switzerland. Pediatr Dermatol 2003;20:482-87.
- Oke OO, Onayemi O, Olasode OA, et al. The prevalence and pattern of superficial fungal infections among school children in Ile-Ife, South-Western Nigeria. Dermatol Res Pract 2014; Dec 10. Doi:10.1155/2014/842917.
- Serarslan G, Akcalı C, Ozer C. Pattern of childhood skin diseases. Turk Aile Hek Derg 2007;11 (1):13-6.
- Gul U, Cakmak SK, Gonul M, et al. Pediatric skin disorders encountered in a dermatology outpatient clinic in Turkey. Pediatric Dermatology. 2008;25(2):277-8.
- Tamer E, Ilhan MN, Polat M, et al. Prevalence of skin diseases among pediatric patients in Turkey. J Dermatol 2008 Jul;35:413-8.
- Karaca S, Kulac M, Demirel R, et al. The prevalence of skin conditions in preschool education centers in Afyonkarahisar. Turkiye Klinikleri J Dermatol 2007; 17 (1): 4-8.
- Gur G. Childhood fungal infections. Turkderm 2011;45 (supp)109-16.
- Paller AS ,Mancini AJ. Skin disorders due to fungi. Hurwitz Clinical Pediatric Dermatology, 2006, 3th Elsevier, Wb Sounders company printed in Chine 2006p:449-478.
- Ertaş R, Kartal D, Utaş S. Clinical evaluation of superficial fungal infections in children. Turk J Dermatol 2015;9:186-9.
- Aktaş A. Yüzeyel Mantar Hastalıkları. In: Tüzün Y, Katogyan A, Serdaroğlu S, et al. (eds) Pediatrik Dermatoloji, Nobel kitabevi, İstanbul,2005.P:645-54.
- Kavak A, Parlak AH, Aydoğan I, et al. Düzce ve Bolu' da 13-19 yaş grubu gençlerde deri hastalıkları-retrospektif bir ön çalışma. Turkderm. 2001; 35 (3): 194-198.
- Rioboo-CrespoMdel R, Planells-del Pozo P, Rioboo-García R. Epidemiology of the most oral mucosal diseases in children. Med Oral Patol Oral Cir Buccal 2005;10:376-87.
- Majorana A, Bardellini E, FLoccini P, et al. Oral mucosal lesions in children from 0 to 12 years old ; ten years' experience. Oral Surg Oral Med Oral Pathol Oral Radiol Endod 2010 ;110;(1):13-8.
- Baldani MH, Lopez CM, Scheidt WA. Prevalence of oral changes in children attending public pediatric clinics in Ponta Grossa. PR, Brazil 2001 15;4:302.
- Yilmaz AE, Gorpelioğlu C, Sarifakioğlu E, et al. Prevalence of oral mucosal lesions from birth to two years. Nigerian Journal of Clinical Practice 2011;14:349-353.

#### Medical Science and Discovery, 2016; 3(7):280-5

- 23. Kose O, Guven G, Ozmen I, et al. The oral mucosal lesions in preschool and school age Turkish children. J Eur Acad Dermatol Venereol 2013;27:136-137.
- Koksal F, Er E, Semati M. Causitive agents of superficial mycoses in Istanbul ,Turkey: retrospective study. Mycopathologia 2009;168(3):117-23.
- Perez Gonzalez M, Torres Rodriguez JM, Martinez-Roig A, et al. Prevalance of tinea pedis, tinea unguium of toenails and tinea capitis. Rev Iberom Micol 2009 ;31: 26 228-32.
- Hapcioglu B, YegenogluY, Disci R, et al. Epidemiology of superficial mycosis (tinea pedis, onychomycosis) in elementary school children in Istanbul, Turkey Coll. Antropol. 30 (2006) 1: 119–124.
- Balci E, Gulgun M, Babacan O, et al. Prevalence and risk factors of tinea capitis and tinea pedis in school children in Turkey. J Pak Med Assoc. 2014 May;64(5):514-8.
- Inanir I, Sahin MT, Gündüz K, et al. Prevalence of skin conditions in primary school children in Turkey differences based on socioeconomic factors. Pediatr Dermatol 2002 ;19:307-11.
- Tekin NS, Sezer T, Altınyazar HC, et al. Prevalence of skin diseases in childhood in the region of Zonguldak: a five-year retrospective. Turkiye Klinikleri J Dermatol 2007;17:92-820.

- Costsarelis G, Botchkarev VO. Disorders of hair and nails. In: Wolf K, Goldsmith LA, Katz SI, et al.( eds). Fitzpatrick's Dermatology in General Medicine. 7rh edn. Newyork, Mc Graw Hill,2008; P: 739-35.
- Gunes S, Calka O. The incidence of onychomycosis in primary children in Istanbul Tıp Araştırmaları Dergisi 2003;1(2):1-3.
- Gupta AK, Skinner AR. Onychomycosis in children: A brief overview with treatment strategies. Pediatr Dermatol 2004;Vol. 21(1) 74–79:74.
- Philpot CC. Dermatophyte onycomycosis in children. Clin Exp Derm 1989;3:203-5.
- Sobjanek M, Michajlowski, Konczalska M, et al. Childhood nail alterations in Polish population. Acta Dermatovenerol Croat 2012;20(2):95-7.
- 35. Gulgun M, Balci E, Karaoglu A, et al. Prevalence and risk factors of onychomycosis in primary school children living in rural and urban areas in Central Anatolia of Turkey. Indian J Dermatol Venereol Leprol 2013;79(6):777-82.

Copyright © 2016 The Author(s); This is an open-access article distributed under the terms of the Creative Commons Attribution License (http://creativecommons.org/licenses/by/4.0), which permits unrestricted use, distribution, and reproduction in any medium, provided the original work is properly cited. All Rights reserved by international journal of Medical Science and Discovery.



Medical Science and Discovery 2016; 3(7):286-9

## Case Report

ISSN: 2148-6832

Doi: 10.17546/msd.80958

# Pregnancy outcome of a case with Swyer syndrome after bilateral gonadectomy and adjuvant chemotherapy

Cenk Gezer<sup>1\*</sup>, Atalay Ekin<sup>1</sup>, Alkim Gulsah Sahingoz Yildirim<sup>1</sup>, Ulas Solmaz<sup>2</sup>, Tugba Karadeniz<sup>3</sup>, Sevil Sayhan<sup>3</sup>, Mehmet Ozeren<sup>1</sup>

#### Abstract

Swyer syndrome is a rare disorder characterized by a phenotypic female with an XY karyotype. We presented a patient with Swyer syndrome with a diagnosis of malignant germ cell tumour. After bilateral gonadectomy and pelvic lymph node dissection, the patient received four courses of bleomycin, etoposide and cisplatin chemotherapy. The patient was free from tumour recurrence after 13years' follow-up. A successful pregnancy was achieved by oocyte donation and in vitro fertilization. Caesarean delivery was performed at 37 gestational weeks due to oligohydramnios and intrauterine growth restriction.

Key words: 46, XY gonadal dysgenesis; chemotherapy; gonadectomy; pregnancy; Swyer syndrome

## Introduction

XY gonadal dysgenesis, known as Swyer syndrome, is a rare disorder characterized by phenotypically female with primary amenorrhea, tall stature, normal appearance of external genitalia, hypoplastic uterus, streak gonads and absence of secondary sex characteristics (1). Since gonads have no hormonal potential, diagnosis of this syndrome is usually made at adolescence. The current practice in Swyer syndrome is prompt removal of the dysgenetic gonads due to high risk of malignant tumour development. Furthermore, long-term combined oestrogen and progesterone therapy is recommended to induce puberty.

A number of successful pregnancies achieved by oocyte donation are described in the literature but cases with malignant germ cell tumours who received chemotherapy or radiotherapy have not been reported so far (2). Here, we report a successful pregnancy in a pure 46, XY gonadal dysgenetic woman with prior diagnosis of malignant germ cell tumour who underwent gonadectomy and received adjuvant chemotherapy.

## **Case presentation**

A 17-year-old female was referred to our department for primary amenorrhea. Detailed examination and investigation for the cause of primary amenorrhea was performed. Patient was of a female phenotype with a 165 cm height and 55 kg in weight. The secondary sexual characteristics including breast development and pubic hair were at Tanner stage III. Female external genitalia were present without evidence of cliteromegaly. The vagina was patent, and there was a small cervix. Pelvic ultrasonography revealed a small uterus (5 x 1.7 x 2 cm) and bilateral adnexal masses with the right side measuring  $12 \times 12$ x 9 cm and left side measuring 10 x 11 x 8 cm (Fig. 1). Intravenous pyelography revealed normal urinary system anatomy and normal functioning kidneys accompanying a small bladder stone. Karyotype analysis demonstrated 46, XY genotype. Hormone levels revealed elevated serum follicle stimulating hormone (65 mIU/mL) and luteinizing hormone (24 mIU/mL) concentrations, a very low estradiol level (14 pg/mL), a normal total testosterone (23.02 ng/dL) and a low free testosterone level (0.08 pg/mL). Results implied primary gonadal failure in a phenotypic female with a male genotype. Tumour markers including CEA, β -hCG, CA-125, CA 19-9, CA 15-3 and AFP were within normal limits.

Laparotomy demonstrated a hypoplastic uterus, normally developed fallopian tubes and bilateral adnexal tumours, which confirmed our diagnosis of pure gonadal dysgenesis. There was no evidence of local or distant metastasis found during the operation. Bilateral gonadectomy and pelvic lymph node dissection were performed.

Received 07-06-2016 Accepted 26-06-2016 Available Online 15-07-2016



<sup>1</sup> Dept of Perinatology, Izmir Tepecik Training and Research Hospital, Izmir, Turkey

<sup>2</sup> Dept of Oncology, Izmir Tepecik Training and Research Hospital, Izmir, Turkey

<sup>3</sup> Dept of Pathology, Izmir Tepecik Training and Research Hospital, Izmir, Turkey

<sup>\*</sup> Corresponding Author: Cenk Gezer E-mail: drcenkgezer@gmailcom Phone: +90 232 433 0608

Gezer et al.

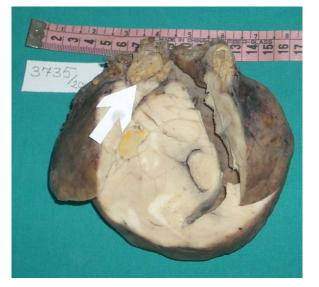

**Figure 1:** The gross appearance of left ovarian dysgerminoma arising from gonadoblastoma. Note the solid and lobulated surface of gonadoblastoma (white arrow).

Paraaortic lymph node dissection was not performed due to Pfannenstiel incision and existing controversies regarding optimal management of germ cell tumours at the time of surgery. Histopathologic examination documented gonadoblastoma on the right streak gonad and gonadoblastoma accompanied by dysgerminoma on the left gonad (Fig. 2). Dysgerminoma was spread beyond the ovarian capsule and lenfovascular space invasion was present. However, none of the lymph nodes showed a malignancy. After surgery, patient received four courses of adjuvant chemotherapy including bleomycin, etoposide and cisplatin. Cyclic oestrogen-progesterone therapy was also started. Postoperative period was uneventful and no recurrence was noted in the follow-up period. Thirteen years after initial diagnosis and at the age of 30 years she underwent in vitro fertilization with donated oocytes. Four fresh embryos were transferred and intrauterine presence of one live foetus noted at 6 weeks. Oestrogen and progesterone treatment was continued during the first trimester of pregnancy. Antenatal period was uneventful until 32 weeks of gestation, later on oligohydramnios has occurred with signs of foetal growth restriction. The Doppler analysis of umbilical and middle cerebral arteries was normal. Antenatal foetal surveillance with non-stress test and Doppler ultrasonography was continued every week until 37 gestational weeks and a healthy male neonate weighing 2460 gr was delivered by caesarean section. Both mother and neonate were discharged with no complications.

#### Discussion

doi

Although Swyer syndrome was described in 1955, first successful pregnancy in a patient with this syndrome was reported about 20 years ago (3). Immense progress in the field of assisted reproduction techniques helps to obtain intact pregnancies in these patients. However, at present, the number of pregnancies with Swyer syndrome is too small to answer several questions regarding maintaining pregnancy and delivery.

Early diagnosis of the Swyer syndrome is crucial because of tumour transformation in the streak gonads and initiation of oestrogen therapy. Approximately 15 to 35% of females with pure gonadal dysgenesis develop gonadoblastoma (4). These are benign tumours arising from persisting undifferentiated gonadal tissue, which have no metastatic potential. The importance of this benign tumour is its potential to be the precursor of other germ cell malignancies such as dysgerminoma, embryonal carcinoma, yolk sac tumour and teratoma. Therefore, prompt surgical removal of dysgenetic gonads is advised after the because the risk for malignant diagnosis transformation increases with increasing age. In some cases, however, first manifestation of the disease can be the malignancy itself. Michala et al. reported that two of the 29 patients were first presented with malignancy before the diagnosis of XY gonadal dysgenesis (5). In our case, we performed bilateral gonadectomy to avoid future malignancies and also to preserve uterus in consideration of fertility. Continuous hormone treatment should be initiated following the diagnosis, especially if gonadectomy is performed. Supplementation of sexual hormones can also regular menarche and induce prevent osteoporosis.

Since women with Swyer syndrome do not produce germ cells, the only way to get pregnant is treatment with donor oocytes. Hormone treatment is needed to prepare the uterus for embryo implantation and should be continued during the first trimester of pregnancy. A few cases of successful pregnancies after oocyte donation and in vitro fertilization have been reported in the literature (6-13). When considering antenatal surveillance, patients with Swyer syndrome should be evaluated separately from patients having a 45,X cell line who are increased risk for aortic dissection and rupture during pregnancy (14). Although most of the pregnancies in women with Swyer syndrome were uneventful, some of them were complicated by unfavourable perinatal outcomes. Creatsas et al.(7), Kan et al.(8), Sauer et al.(9), and Ko et al.(10) observed hypertensive diseases in their cases with Swyer syndrome.

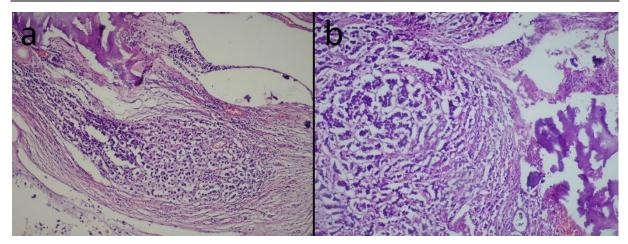

doi

**Figure 2: (a):** Dysgerminoma is characterized by nests of round germ cells with vacuolated clear cytoplasm and large calcifications; Haematoxylin-eosin, x200 (b): Dysgerminoma consists of nests and cords of tumour cells and divided by occasional fibrous bands with lymphocytes; Haematoxylin-eosin, x100

Unlike others, Creatsas et al.(7), diagnosed blood pressure elevation in first trimester of pregnancy. Tulic et al.(11) reported reduced amniotic fluid at 39th week of gestation. Fedder et al.(12) presented a case of uterine rupture at 19 weeks of gestation in a patient with Swyer syndrome. They attributed this catastrophic event to the weakness of the uterine wall.

Preconceptional chemotherapy and radiotherapy is another (major) concern in women with malignant tumours and fertility desire. These adjuvant therapies found to be associated with increased preterm labour risk (15). None of the published reports of Swyer syndrome described a pregnancy after treatment with chemotherapy or radiotherapy for malignant germ cell tumours. Chen at al. reported a successful pregnancy in a patient with gonadoblastoma and accompanying mixed germ cell tumour but in their case they opted not to use adjuvant treatment because of aforementioned concerns (2). Our patient received four courses of bleomycin, etoposide and cisplatin therapy for treatment of dysgerminoma and any related side effects or any foetal anomaly was not observed. The only pathological event was the reduced amniotic fluid and late onset growth retardation without any other signs of foetal distress. In addition, no malignancy recurrence was noted in 13 years' of follow-up period

As in our case, caesarean section was chosen as the method of the delivery in most of the cases. One of the possible reasons for the relative high prevalence of caesarean delivery in patients with Swyer syndrome is the android shape of pelvis which may predispose them to abnormalities of labour. Another reason is that uterine size in 46, XY patients tend to be smaller than the normal population (4). It is suggested that hormone receptors which react to prostaglandin and oxytocin may be deficient in hypoplastic uterus.

However, there is no evidence that vaginal delivery should be avoided. Siddique et al. and Michala et al. reported successful vaginal deliveries in their cases, suggesting that normal uterine function including vaginal delivery is possible in patients with Swyer syndrome (5, 13).

In summary, we presented the case of first known successful pregnancy achieved in a patient with Swyer syndrome after chemotherapy along with bilateral gonadectomy. Although achieving a pregnancy in the absence of ovaries is common in contemporary medicine, our case revealed the significance of conservative surgical management even in advanced stage diseases. It should be noted that increasing survival rates in patients affected by oncological disease and advances in reproductive medicine have led to the development and increasing use of various fertility preservation techniques.

**Conflict of Interest:** The authors declare no potential conflicts of interest with respect to the research, authorship, and/or publication of this article.

**Ethical issues:** All Authors declare that Originality of research/article etc... and ethical approval of research, and responsibilities of research against local ethics commission are under the Authors responsibilities. The study was completed due to defined rules by the Local Ethics Commission guidelines and audits.

**Aknowledgement:** Role of Authors: **AE:** Data collection, Manuscript writing/editing. **AGSY:** Manuscript writing/editing. **US:** Manuscript writing/editing. **TK:** Data collection, Data analysis. **SS:** Data collection, Data analysis. **MO:** Manuscript Editing

- Swyer GI. Male pseudohermaphroditism: a hitherto undescribed form. British medical journal. 1955 Sep 17;2(4941):709-12. PubMed PMID: 13250193. PMCID: 1980764.
- Chen MJ, Yang JH, Mao TL, Ho HN, Yang YS. Successful pregnancy in a gonadectomized woman with 46,XY gonadal dysgenesis and gonadoblastoma. Fertility and sterility. 2005 Jul;84(1):217. PubMed PMID: 16009184.
- Frydman R, Parneix I, Fries N, Testart J, Raymond JP, Bouchard P. Pregnancy in a 46, XY patient. Fertility and sterility. 1988 Nov;50(5):813-4. PubMed PMID: 3181493.
- Hughes IA, Houk C, Ahmed SF, Lee PA, Group LC, Group EC. Consensus statement on management of intersex disorders. Archives of disease in childhood. 2006 Jul;91(7):554-63. PubMed PMID: 16624884. PMCID: 2082839.
- Michala L, Goswami D, Creighton SM, Conway GS. Swyer syndrome: presentation and outcomes. BJOG : an international journal of obstetrics and gynaecology. 2008 May;115(6):737-41. PubMed PMID: 18410658.
- Dirnfeld M, Bider D, Abramovicia H, Calderon I, Blumenfeld Z. Subsequent successful pregnancy and delivery after intracytoplasmic sperm injection in a patient with XY gonadal dysgenesisms. European journal of obstetrics, gynecology, and reproductive biology. 2000 Jan;88(1):101-2. PubMed PMID: 10659926.
- Creatsas G, Deligeoroglou E, Tsimaris P, Pantos K, Kreatsa M. Successful pregnancy in a Swyer syndrome patient with preexisting hypertension. Fertility and sterility. 2011 Aug;96(2):e83-5. PubMed PMID: 21782051.
- Kan AK, Abdalla HI, Oskarsson T. Two successful pregnancies in a 46,XY patient. Human reproduction. 1997 Jul;12(7):1434-5. PubMed PMID: 9262272.

doi

- Sauer MV, Lobo RA, Paulson RJ. Successful twin pregnancy after embryo donation to a patient with XY gonadal dysgenesis. American journal of obstetrics and gynecology. 1989 Aug;161(2):380-1. PubMed PMID: 2764056.
- Ko PC, Peng HH, Soong YK, Chang SD. Triplet pregnancy complicated with one hydatidiform mole and preeclampsia in a 46,XY female with gonadal dysgenesis. Taiwanese journal of obstetrics & gynecology. 2007 Sep;46(3):276-80. PubMed PMID: 17962110.
- Tulic I, Tulic L, Micic J. Pregnancy in patient with Swyer syndrome. Fertility and sterility. 2011 Apr;95(5):1789 e1-2. PubMed PMID: 21195397.
- Fedder J, Ørskov M, Rubeck PK. Pregnancies in XY women: Is a weak myometrium cause of complications during pregnancy and delivery? Asian Pac J Reprod 2013;2(1):76-9.
- Siddique H, Daggett P, Artley K. Successful term vaginal delivery in a 46,XY woman. International journal of gynaecology and obstetrics: the official organ of the International Federation of Gynaecology and Obstetrics. 2008 Jun;101(3):298-9. PubMed PMID: 18280476.
- Practice Committee of the American Society for Reproductive M. Increased maternal cardiovascular mortality associated with pregnancy in women with Turner syndrome. Fertility and sterility. 2006 Nov;86(5 Suppl 1):S127-8. PubMed PMID: 17055808.
- 15. Herrmann T, Thiede G, Trott KR, Voigtmann L. [Offsprings of preconceptionally irradiated parents. Final report of a longitudinal study 1976-1994 and recommendations for patients' advisory]. Strahlentherapie und Onkologie : Organ der Deutschen Rontgengesellschaft [et al]. 2004 Jan;180(1):21-30. PubMed PMID: 14704841. Nachkommen prakonzeptionell bestrahlter Eltern. Abschlussbericht einer Longitudinalstudie 1976-1994 und Empfehlungen zur Patientenberatung.

Copyright © 2016 The Author(s); This is an open-access article distributed under the terms of the Creative Commons Attribution License (http://creativecommons.org/licenses/by/4.0), which permits unrestricted use, distribution, and reproduction in any medium, provided the original work is properly cited. All Rights reserved by international journal of Medical Science and Discovery.



Medical Science and Discovery 2016; 3(7):290-4

Case Report

Doi: 10.17546/msd.19842

## Primary small B cell non-Hodgkin Lymphoma of the Lacrimal Sac Upon Chronic Dacryocystitis

Murat Gumussoy<sup>1\*</sup> Sinan Uluyol<sup>1</sup> Gokhan Kurtoglu<sup>1</sup> Tolga Kandogan<sup>1</sup> Ibrahim Cukurova<sup>1</sup>

## Abstract

**Objective:** Primary non-Hodgkin lymphoma of the lacrimal sac is an extremely rare tumor. In this article, we report a 44-year-old female who was referred for dacryocystorhinostomy with complaints of epiphora and swelling on the right lacrimal sac region. She had slight epiphora for 8 years, which increased within 6 months, with concomitant swelling between the eye and the nose. A hard and fixed mass was detected on palpation just below the medial canthus. Magnetic resonance imaging showed a 30x35 mm tumoral, lesion which invaded the medial wall of the right orbit and compressed the medial rectus muscle. Histopathologic examination of the tumor revealed a small B cell non-Hodgkin lymphoma. As a conclusion, we suggest that if symptoms of a chronic dacryocystitis patient deteriorates, malignancy should be suspected

## Introduction

Malignant tumors of the lacrimal sac are unusual and most of them are epithelial tumors. Primary non-Hodgkin lymphomas (NHL) of this area are extremely rare[1-3]. These patients have symptoms like epiphora and swelling in periorbital region. Early suspicion and immediate biopsy are prerequisites for the diagnosis of malignancies in this area.

We present a patient with primary B cell NHL of the lacrimal sac developed secondary to chronic dacryocystitis and reviewed literature.To our knowledge it is the first case that primary lymphoma of the lacrimal sac was developed secondary to chronic dacryocystitis

## **Material and Methods**

Forty-four years old female patient with complaints of epiphora on the right eye for eight years and a growing mass in the right periorbital region for six months referred to our clinic with preliminary diagnosis of chronic dacryocystitis.

Physical examination revealed a firm, non-tender and irregular mass extending from medial canthus through nasolabial sulcus and lateral nasal cavity (Picture 1).

Endoscopic nasal examination revealed hyperemic mucosa with edema at the level of lacrimal sac.

In the ophthalmologic examination, there was no drainage through right nasolacrimal system by irrigation, and eye movements were within normal limits.

Anterior segment, optical disc, macula and visual examination were found within normal limits in both eyes.

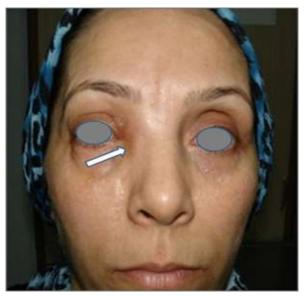

**Picture 1**: Physical examination (right eye and solid mass involving the lacrimal sac region

Received 24-05-2016 Accepted 23-06-2016 Available Online 15-07-2016



<sup>1</sup> Tepecik Educational and Training Hospital Yenisehir, Izmir

<sup>\*</sup> Corresponding Author :Murat Gumussoy: E-mail: mgumussoy@hotmail.comPhone: +90 232 444 35 60

Magnetic resonance imaging scans showed a mass of  $30 \times 35$  mm in size, invading the nasal side of the right orbita, including the right nasolacrimal duct and continuing to the level of inferior nasal concha. Compression of the medial rectus muscle was observed. Other structures were normal in right orbita (Picture 2).

Multiple incisional biopsies were made from the mass and sent to pathology department. Histopathological examination of the specimens revealed a mixture of small to medium sized, mildly atypical uniform lymphocytes (Figure 3A, B).

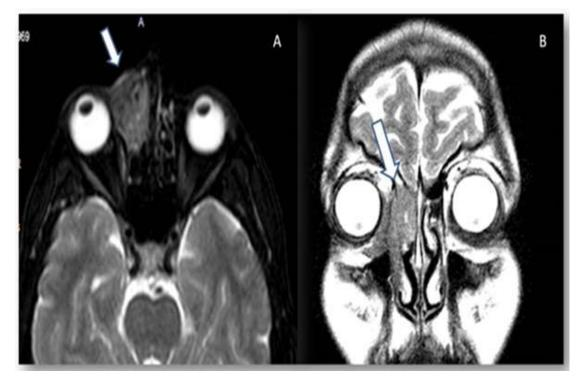

**Picture 2**: Magnetic resonance imaging (coronal and axial) revealed a 30 X 35 mm solid mass involving the right lacrimal sac region.

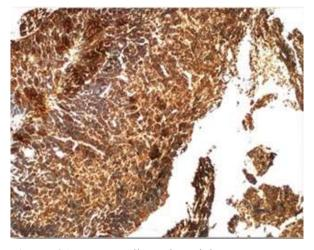

**Picture 3A** Hematoxylin-eosin staining, monotonous, round-to-oval nuclei, indistinguishable from the cytoplasm tumor cells (second) (H&E, X400)

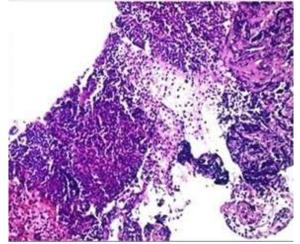

**Picture 3B** Diffuse membranous staining lymphocytes with CD20, X100 (CD20;Immuno-histochemistry for the B-cell Marker.)

Medical Science and Discovery, 2016; 3(7):290-4

http://dx.doi.org/10.17546/msd.19842

Immunohistochemically, tumor cells were negative for TTF1, NSE, synaptophysin, chromogranin and positive for leukocyte common antigen. The lymphoid cells were strongly and diffuse positive for CD79a, CD20, bcl-2 and negative for CD3, CD45Ro (Figure 3B). Histopathologic and immunohistochemical findings revealed a small B cell non-Hodgkin lymphoma.

Afterwards, whole body scans were performed and the patient was found free of any metastasis. The patient was treated with CHOP regimen chemotherapy (CT) for 8 cycles. Two months after the end of chemotherapy, only moderate epiphora was observed during physical examinations.

#### Discussion

Lymphoma arising in the lacrimal sac is extremely rare. In literature, nearly 50 cases of primary lacrimal sac lymphoma have been described over a period of 30 years. Primary neoplasms originating from lacrimal sac are epithelial (75%) or non-epithelial (25%) tumors, such as mesenchymal tumors (12%), melanoma (5%), and malignant lymphomas (6%).[1-4] Carlin and Henderson[1] reported the median age at onset to be 51 years for lacrimal sac lymphoma. Primary nasolacrimal duct lymphoma is more common in females[3,4]. Predominant symptoms of lacrimal sac lymphoma are epiphora and swelling like acute attack of chronic dacryocystitis[1-3]. Blood in the tears has been reported only once. Our case was a forty-four year old female patient with complaints of epiphora on the Eye Study (6). However, a insignificant increased risk of cortical cataract (5) and posterior subcapsular cataract (6) were also reported in these studies respectively in a similar way to our results. Our study differs from these trials with our cataract assessment technique and in our opinion this is one of the strengths of our study. Having not been using data from medical records, we may have reduced the risk of '' misclassification bias''. Sure, encountering with some artefacts in the LD analysis process is possible but we have tried to avoid from these artefacts by using a standardization method in the measurement procedure.

Nonetheless, some factors such as back scattering of light from the anterior lens area, shadows and light attrition may decrease the amount of light transmitted to the posterior pole of the lens and this may have caused nuclear and posterior area to appear less dense (26). Another limitation of the current study is that it is a not prospective cohort study. We have performed two-way ANOVA, ANCOVA and multiple regression analysis in order to evaluate the effect of gender and age on LD. Although statin use was still found to be more effective on LD than age and gender, our results may have been influenced by some other unpredictable factors.

Publication	Age	Sex	Symptoms	Pathological Diagnosis	Treatment	Follow-up /Months
Palamar M. [9]	55	F	Epiphora	DLBCL	СНОР	Alive/25
Kajita F [10]	77	М	epiphora and swelling	DLBCL	RT (30.6 Gy total dose)	Alive/12
Chai CK [11]	72	F	epiphora and swelling	DLBCL	Surgery fisrt After recurrence CHOP	Alive/12
Maharajah KR [12]	60	F	epiphora and swelling	Small-B-cell lymphoma	Fudorubin cyclophosphamide	Ex (pulmonary embolism)
Gao HW [13]	41	F	epiphora and swelling	DLBCL	СНОР	Alive/14
de Palma P [14]	72	F	epiphora and swelling	DLBCL	CHOP first. After skin recurrence CHOP and VEP	Ex (heart failure)
Ustaalioglu BB [15]	65	М	epiphora and swelling	Small Lymphocytic lymphoma	Surgery	Alive/8
Schefler AC. [17]	10	М	epiphora and swelling	MALT lymphoma	Excisional surgery first, than chemotheraphy	Alive/30
Köksal Y. [16]	9	F	Swelling	DLBCL	Excisional surgery first, than chemotheraphy	Alive/12
Our case	44	F	epiphora and swelling	Small B-cell lymphoma	СНОР	Alive/24

We have excluded the patients with any refractive errors within  $\pm$  3 diopters spherical equivalent and any systemic diseases such as diabetes mellitus, connective-tissue diseases. hypertension and Nevertheless, we know that anti-hyperlipidemic treatment is used for cardiovascular disorders and the patients usually have comorbidities. Surely, some factors like these may have affected our resultsright eve for eight years and a growing mass in the right periorbital region for six months, and pathological diagnosis of the tumor was lymphoma. This case is consistent with literature as the age and complaints of the patient, and also pathological diagnosis being more frequently seen in female patients.

Primary lymphoma of the lacrimal sac is usually Bcell origin. Majority of B cell lymphomas are diffuse large B cell lymphomas (DLBCL) that runs an

aggressive course but potentially curable [6]. The other common group is mucosa associated lymphoid tissue (MALT) type lymphomas. Only 1 case of natural killer T- cell lymphoma (NK/T-cell type) was presented before. Its prognosis is worse than the others [7]. Our case was small B cell lymphoma but biopsy specimen size was not enough for subtyping.

The treatment modalities consist of surgery, radiotherapy (RT), CT or a combination of both. RT and/or CT are considered as the primary and definitive treatment [3-5]. Extensive surgery is avoided for functional and cosmetic preservation of the eye [6,7].

In order to obtain a biopsy we used transnasal endoscopic approach to prevent skin spread of the tumor and cosmetic deformity. After the histopathological diagnosis of NHL, the patient was given a CHOP regimen of 8 cycles similar to current approach.

Most common pathology of previous ten years cases was DLBCL (60%). One of them were small B-cell lymphoma like our case and one of them was MALT lymphoma. Chai CK[11] et al. performed surgery and after one year follow up when local recurrence occurred at hard palate level, they gave 6 cycles of CT. Kajita[10] et al. proposed RT and their patients underwent RT with 30.6 Gy in total dose. Cases of Schefler[17] et al. and Koksal[16] et al. were in childhood age. Both authors preferred CT regimens after excisional surgery. Ustaalioglu[15] performed surgery alone as a treatment. The other authors preferred CT, mostly CHOP protocol. Two patients treated with CT protocols died also because of systemic factors. Except these two patients no evidence of recurrent tumors has been seen for any other patients with a mean follow-up of 17 months and these treatments have controlled the disease successfully without medical complications. Generally there was no significant difference in survival rates

between RT and CT and five year overall survival rate of patients were 80 % [9 -17] (Table 1).

The major adverse factors that affect the prognosis of primary lymphoma of nasolacrimal duct seem to be clinical stage and histological type[6-8]. Our patient was treated with CT and at 24 months follow-up she was alive and free of the disease. There was only one case of small B-cell lymphoma of nasolacrimal duct was reported before and that case died of other causes (pulmonary thromboembolism). So for this histological subtype there is not enough data on survival in comparison to our case.

#### Conclusion

Lymphoma of the lacrimal sac is an extremely rare tumor. Suspicion and immediate biopsy are prerequisites for the early diagnosis of malignancies in this area. Otorhinolaryngologists and ophthalmologists must be aware of lacrimal sac tumors in patients with epiphora and rapid swelling.

**Conflict of Interest:** The authors declare no potential conflicts of interest with respect to the research, authorship, and/or publication of this article.

**Ethical issues:** All Authors declare that Originality of research/article etc... and ethical approval of research, and responsibilities of research against local ethics commission are under the Authors responsibilities. The study was completed due to defined rules by the Local Ethics Commission guidelines and audits.

Acknowledgement: Role of Authors: MG: Data collection, Manuscript writing/editing. SU: Manuscript writing/editing. GK: Manuscript writing/editing. TK: Data collection, Data analysis. IC: Data collection, Data analysis, Manuscript Editing

#### References

- 1. Carlin R, Henderson JW. Malignant lymphoma of the nasolacrimal sac. Am J Ophthalmol. 1974;78:511–3.
- Malinvaud D, Badoual C, Rubio MT, Halimi P, Bonfils P. Extraosseous plasmacytoma of the lacrimal duct. B-ENT. 2012;8:285-8.
- Parmar DN, Rose GE. Management of lacrimal sac tumours. Eye 2003; 17:599-606.
- L D Sjö, E Ralfkiaer, B R Juhl, J U Prause, T Kivelä, C Auw-Haedrich, et al. Primary lymphoma of the lacrimal sac: an EORTC ophthalmic oncology task force study. Br J Ophthalmol. 2006; 90:1004–9.
- Erickson BA, Massaro BM, Mark LP, Harris GJ. Lacrimal collecting system lymphomas: integration of magnetic resonance imaging and therapeutic irradiation. Int J Radiat Oncol Biol Phys. 1994; 29:1095-1103.
- Gatter KC, Warnke RA. Intravascular large B-cell lymphoma. In: Jaffe ES, Harris NL, Stein H, et al, eds. Pathology and Genetics of Tumours of Hematopoietic and Lymphoid Tissues. Lyon, France: IARC Press: 2001; 177-178. World Health Organization Classification of Tumours.

dol

- Isaacson PG, Berger F, Muller-Hermeling HK, et al. Extra nodal marginal zone B-cell lymphoma of mucosaassociated lymphoid tissue (MALT lymphoma). In: Jaffe ES, Harris NL, Stein H, et al. World Health Organization classification of tumours. Pathology and genetics of tumours of haematopoietic and lymphoid tissues. Lyons: IARC Press. 2001:157–60.
- Miller TP, Dahlberg S, Cassady JR, et al. Chemotherapy alone compared with chemotherapy plus radiotherapy for localized intermediate- and high-grade non-Hodgkin's lymphoma. N Engl J Med. 1998; 339:21-26.
- Palamar M, Midilli R, Ozsan N, Egrilmez S, Sahin F, Yagci A. Primary diffuse large B-cell lymphoma of the lacrimal sac simulating chronic dacryocystitis. Auris Nasus Larynx. 2011; 38:643-5.
- Kajita F, Oshitari T, Yotsukura J, Asanagi K, Baba T, Kishimoto T, et al. Case of primary diffuse large B-cell lymphoma of lacrimal sac in a Japanese patient. Clin Ophthalmol. 2010; 23:1351-4.
- Chai CK, Tang IP, Tan TY. Primary lacrimal sac lymphoma with recurrence: a case report. Med J Malaysia. 2013; 68:269-70.

- Maharajah KR, Hussein A, Mohamad H, Khan SA, At LS. Primarynon-Hodgkins lymphoma of the lacrimal sac: mortality-related epiphora. Orbit. 2009; 28:306-8.
- Gao HW, Lee HS, Lin YS, Sheu LF. Primary lymphoma of nasolacrimal drain age system: a case report and literature review. Am J Otolaryngol. 2005; 26:356-9.
- de Palma P, Ravalli L, Modestino R, Grisanti F, Casillo F, Marzola A. Primary lacrimal sac B-cell immunoblastic lymphoma simulating an acute dacryocystitis. Orbit. 2003; 22:171-5.
- Ustaalioglu BB, Bilici A, Seker M, Gumus M, Ozdemir N, Salman T, et al. Bilateral primary small lympho cytic lymphoma of the lacrimal sac and review of the literature. Leuk Res. 2009; 33:e184-5.
- Köksal Y, Kiratli H, Varan A, Akçören Z, Büyükpamukçu M. Primary lacrimal sac non-Hodgkin's lymphoma in a child. Int J Pediatr Otorhinolaryngol. 2005; 69:1551-3.
- 17. Schefler AC, Shields CL, Shields JA, Demirci H, Maus M, Eagle RC Jr. Lacrimal sac lymphoma in a child. Arch Ophthalmol. 2003;121:1330-3

Copyright © 2016 The Author(s); This is an open-access article distributed under the terms of the Creative Commons Attribution License (http://creativecommons.org/licenses/by/4.0), which permits unrestricted use, distribution, and reproduction in any medium, provided the original work is properly cited. All Rights reserved by international journal of Medical Science and Discovery.



MEDICAL SCIENCE & DISCOVERY

ISSN: 2148-6832 Lycia Press LONDON UK



International Journal of Medical Science and Discovery Open Access Scientific Journal July 2016, Vol.3, No.7

www.medscidiscovery.com